



Chicken or the Egg: Microbial Alterations in Biopsy Samples of Patients with Oral Potentially Malignant Disorders

Gabor Decsi¹ · Jozsef Soki² · Bernadett Pap³ · Gabriella Dobra³ · Maria Harmati³ · Sandor Kormondi⁴ · Tibor Pankotai⁵ · Gabor Braunitzer⁶ · Janos Minarovits⁷ · Istvan Sonkodi¹ · Edit Urban² · Istvan Balazs Nemeth⁸ · Katalin Nagy¹ · Krisztina Buzas^{3,7} 

Received: 8 June 2018 / Accepted: 19 July 2018 / Published online: 27 July 2018
© Arányi Lajos Foundation 2018

Abstract

Oral carcinogenesis often leads to the alteration of the microbiota at the site of the tumor, but data are scarce regarding the microbial communities of oral potentially malignant disorders (OPMDs). Punch biopsies were taken from healthy and non-healthy mucosa of OPMD patients to analyze the microbiome using metagenome sequencing. In healthy oral mucosa biopsies the bacterial phyla *Firmicutes*, *Fusobacteria*, *Proteobacteria*, *Actinobacteria* and *Bacteroidetes* were detected by Ion Torrent sequencing. The same phyla as well as the phyla *Fibrobacteres* and *Spirochaetes* were present in the OPMD biopsies. On the species level, there were 10 bacterial species unique to the healthy tissue and 35 species unique to the OPMD lesions whereas eight species were detected in both samples. We observed that the relative abundance of *Streptococcus mitis* decreased in the OPMD lesions compared to the uninvolved tissue. In contrast, the relative abundance of *Fusobacterium nucleatum*, implicated in carcinogenesis, was elevated in OPMD. We detected markedly increased bacterial diversity in the OPMD lesions compared to the healthy oral mucosa. The ratio of *S. mitis* and *F. nucleatum* are characteristically altered in the OPMD lesions compared to the healthy mucosa.

Keywords OPMD · Oral microbiome · Metagenome sequencing · Lichen · Leukoplakia

Introduction

Numerous scientific data demonstrate the altered bacterial colonization of cancerous tissue, but the causality of microbial alteration has not clarified yet.

The role of oral microbes in the development of oral potentially malignant disorder (OPMD) and oral squamous cell carcinoma (OSCC) is periodically reevaluated, since OPMD or OSCC may develop in the absence of the traditional risk factors like smoking, alcohol consumption and betel nut use [1–3]. While the microbiological background of oral squamous cell carcinoma was intensively studied in the last two decades, less attention has been paid to OPMD in this respect [4].

OPMD is a group of disorders of diverse etiologies, frequently associated with tobacco consumption and mutations in the DNA of oral epithelial cells. A fraction of OPMD undergoes clinical and histomorphological alterations that lead to the development of OSCC. These disorders include leukoplakia, erythroplakia, oral lichen planus, submucous fibrosis, and actinic cheilitis [5, 6]. In addition, inherited cancer syndromes such as xeroderma pigmentosum and Fanconi's

✉ Krisztina Buzas
kr.buzas@gmail.com; buzas.krisztina@brc.mta.hu

¹ Faculty of Dentistry, Department of Oral Surgery, University of Szeged, Tisza Lajos krt. 64, Szeged H-6720, Hungary

² Albert Szent-Gyorgyi Clinical Centre, Institute of Clinical Microbiology, University of Szeged, Semmelweis u. 6, Szeged H-6725, Hungary

³ Biological Research Centre, Hungarian Academy of Sciences, Temesvári krt. 62, Szeged H-6726, Hungary

⁴ Albert Szent-Gyorgyi Clinical Centre, Department of Traumatology, University of Szeged, Semmelweis u. 6, Szeged H-6725, Hungary

⁵ Department of Biochemistry and Molecular Biology, University of Szeged, Kozep fasor 52, Szeged H-6726, Hungary

⁶ dicomLAB Ltd., Pulz u. 46/b, Szeged H-6724, Hungary

⁷ Faculty of Dentistry, Department of Oral Biology and Experimental Dental Research, University of Szeged, Tisza Lajos krt. 64, Szeged H-6720, Hungary

⁸ Department of Dermatology and Allergology, University of Szeged, Szeged H-6720, Hungary

anemia are also associated with an increased incidence of malignant tumors, among them oral carcinoma [6].

Leukoplakia is defined as "A white plaque of questionable risk having excluded (other) known diseases or disorders that carry no increased risk for cancer". Leukoplakia is six times more common among smokers than among non-smokers [6]. These lesions are divided into homogenous (simplex) and non-homogenous types. The non-homogenous types based on the cellular variability are verrucous leukoplakia, nodular leukoplakia and erythroleukoplakia [7]. Proliferative verrucous leukoplakia (PVL) is a subtype of verrucous leukoplakia that shows resistance to treatment and a high rate of malignant transformation. It is more frequent among elderly women, in many cases without smoking in the anamnesis. Distinct histopathological changes, like hyperkeratosis with or without dysplasia, may accompany the transition of PVL to verrucous hyperplasia and verrucous carcinoma [6].

There are conflicting results regarding the association of leukoplakia and human papillomavirus (HPV) infection [6, 8]. The role of torque teno virus (TTV) [9, 10], Epstein-Barr virus (EBV) [11] and *Candida albicans* [8, 12–16] in leukoplakia development and carcinogenesis remains to be clarified, too. Additionally, it has been also demonstrated that specific bacterial infections like *Helicobacter pylori* [17] or the intracellular *Mycoplasma salivarium* [18] could also be involved in this process.

A disbalance in the oral microbial flora can be also accompanied with leukoplakia and carcinogenesis, as suggested by the association of periodontal inflammation with leukoplakia [19] and a changing bacterial flora in the saliva and on the oral mucosal surfaces of patients with OPMD [20, 21].

Lichen planus (LP) is a chronic, idiopathic, inflammatory disease of the oral mucosa or the skin, presenting as a white lesion when it affects the oral cavity (oral lichen planus, OLP). A crucial aspect of the pathomechanism of OLP is the accumulation of CD8+ T lymphocytes under the basal cell layer of the oral mucosa, which causes DNA damage and the apoptosis of the keratinocytes by antigen-specific cell-mediated immune response, and also basement membrane degradation [22–25]. According to the most accepted hypothesis, chronic stimulation from the inflammatory and stromal cells provides the initial signal which lead to the abolished growth control of epithelial cells. Additionally, oxidative stress induced DNA damage could also lead to neoplastic changes, but the initial event leading to this signal cascade activation has not been characterized yet. Based on the increasing evidence viral, fungal, and bacterial antigens have all been suggested [26–34] as a potential initiating factor in LP. If there is a relationship between the bacterial flora and OLP, the question is whether the trigger area is in the oral cavity, or at another area of the body, such as the skin, the gastrointestinal tract, the larynx or

the eyes. If oral bacterial infection could initiate OLP development, it is not clear whether a single bacterial species could initiate the OLP transformations, or is it the interaction of several species during the process? Additionally, the disturbed balance of the normal bacterial flora could also be involved in the initial steps of OLP activation.

In our experimental setup, we examined the oral microbiome of patients diagnosed with OPMD. We compared the microbiome of healthy and non-healthy mucosal surfaces. Using metagenome sequencing, we detected markedly increased bacterial diversity in the OPMD lesions compared to the healthy oral mucosa. In parallel, in the OPMD lesions there was a reduced representation of distinct *Streptococcus* species that dominate the bacterial community of healthy oral mucosa.

Materials and Methods

Patient Selection

Potential participants were interviewed by the clinical coordinators at the University of Szeged, Faculty of Dentistry. Every potential participant was informed about the ethical permission of the study and received both written and oral information on the goals and procedures of this study. The initial participants were selected by volunteering activity and the detailed questionnaire on family anamnesis, chronic diseases, medication-, alcohol-, tobacco- and drug consumption, oral hygiene, and sexual habits was filled out by the volunteers. Eligibility was determined based on the results of this questionnaire. Female and male subjects over 18 years of age were eligible for the study, provided that they were able to provide signed and dated informed consent and if they did not meet any of the exclusion criteria. As for the patient group, an established diagnosis of OPMD was also a requirement. The exclusion criteria included vital signs outside the acceptable range at the screening visit (i.e., blood pressure > 140/90 mmHg, oral temperature > 37 °C, heart rate > 100/min), pregnancy, the potential subject being a sex worker, topical antibiotic treatment up to 7 days before the screening visit, and the use of the following drugs within 2 months before the screening visit: systemic antibiotics, corticosteroids, cytokines, methotrexate or immunosuppressive cytotoxic agents, or large doses of commercial probiotics ($\geq 10^8$ CFU mL⁻¹ organisms per day). No patients were on specific diet, nor on antibiotic therapy in the previous 6 months. The clinical characteristics and brief medical history of the patient group is given in Table 1.

The study protocol conformed to the Declaration of Helsinki in all respects and was approved by the Institutional Ethics Committee of the University of Szeged (No. 3161).

Table 1 The brief medical history of patients

| patient # | 1 | 2 | 3 | 4 | 5 | 6 | 7 |
|---------------------------------------|--|--|---|---|---|---|---|
| sex | ♂ | ♂ | ♀/2 PM | ♀/2 PM | ♂ | ♂ | ♀/1 PM |
| age | 60 | 73 | 62 | 57 | 85 | 54 | 77 |
| clinical diagnosis | leukoplakia verrucosa labii | leukoplakia proliferativa verrucosa gingivae | lichen reticularis et atrophicans buccae et linguae | lichen reticularis et hypertrophicus buccae | lichen reticularis buccae | lichen atrophicans buccae | lichen reticularis et atrophicans buccae et gingivae |
| pathological diagnosis | OPMD - verrucous hyperplasia | OPMD – lichenoid gingivitis with hyperplasia, reactive changes, together with basal cell dysplasia | OPMD – lichenoid buccitis with hyperplasia and reactive changes | OPMD – lichenoid buccitis with hyperplasia and reactive changes | OPMD – lichenoid buccitis with reactive changes | OPMD – lichenoid buccitis with massive hyperplasia and reactive changes | OPMD – lichenoid buccitis with hyperplasia and reactive changes |
| systemic diseases | HT, onychomycosis, MI, cGa, cDu, IHD | HT, hChol, hTG | no | HT | HT, hypothy., h.uricemia | no | HT, DM, RA, h.uricemia, hyperthy., hChol |
| allergy | no | no | no | no | medicine allergy | no | no |
| pack years of smoking | 10 | 0 | 0 | 0 | 20 | 20 | 2.5 |
| alcohol consumption/day | no | 2–3 unit (wine) | no | no | 2 unit (wine) | no | no |
| frequency of tooth- brushing | every week | many times a day | many times a day | many times a day | once a day | many times a day | many times a day |
| use of oral rinse | no | many times a day, changed active | no | Listerine/ Corsodyl | no | Listerine/ Meridol | Listerine |
| sexual activity | none in the past 4 yrs | active | active | active | active | active | active |
| history of oral sexual activity | no | no | no | yes | no | yes | no |
| medications at the time of the study: | Asactal, Concor, Pantoprazol, Roxera, Apranax, Tritace | Lipidil, Xeter, Chinotal, Nortivan, Agen, Aspirin Protect | Ø | Betaserc, Nootropil, Prenessa, Frontin | Tiroxin, Milurit, Warfarin | Ø | 1 |

Abbreviations: OPMD: oral potentially malignant disorder; PM: postmenopausal; 1/2: parity; HT: hypertension; MI: Myocardial infarct; cGa: chronic gastritis; cDu: chronic duodenitis; IHD: ischemic heart disease; hChol: hypercholestermaemia; hTG: Hypertriglyceridaemia; hTG: diabetes mellitus; RA: rheumatoid arthritis; hypothy: hypothyreosis, hyperthy:hyperthyreosis, h.uricemia: hyperuricemia

Table 2 The histopathological characteristics of the biopsies

| patient # | 1 | 2 | 3 | 4 | 5 | 6 | 7 |
|----------------------|-----|-----|-----|-----|-----|-----|-----|
| OPMD | + | + | + | + | + | + | + |
| hyperkeratosis | + | ++ | +++ | +++ | + | +++ | +++ |
| hyperplasia | +++ | ++ | + | +++ | – | +++ | +++ |
| reactive atypia | – | + | – | + | – | + | + |
| dysplasia | – | + | – | – | – | – | – |
| lichenoid infiltrate | + | +++ | ++ | +++ | +++ | +++ | ++ |
| MT | – | – | – | – | – | – | – |

Abbreviations: (– no, + mild, ++ moderate, +++ severe; OPMD: oral potentially malignant disorder; MT: malignant transformation)

Tissue Sample Collection for Metagenome Sequencing, Histopathological Assessment

As a classical method for tissue sample collection from mucosal lesions in the oral cavity, we used punch biopsy. The biopsy was made with punches 4 mm in diameter. We collected 2 identical samples from the intralesional area: one sample was taken for hematoxylin-eosin (HE) staining, and an additional sample for metagenome sequencing. Additionally, we also collected a third, control specimen from the ipsilateral healthy mucosa for metagenome sequencing. The specimens contained the mucosa, and submucosal connective tissue. Samples for metagenome sequencing were collected in Eppendorf tubes filled with 20 mM potassium phosphate buffer (pH 7.0), and stored at -20°C . Tissue samples for HE staining were fixed in

formaldehyde solution, and sent for histopathological assessment. Pathological dataset (Table 2) included the absence or presence, together with severity of hyperkeratosis, hyperplasia, reactive atypia, dysplasia, and lichenoid infiltrate [35].

Metagenomic DNA Isolation

Total DNA was isolated from patient samples as described previously, with minor modifications [36]. Briefly, samples (600 μL) were suspended in 650 μL of extraction buffer (100 mM TrisCl, pH 8.0, 100 mM EDTA, pH 8.0, 1.5 M NaCl, 100 mM sodium phosphate, pH 8.0, 1% CTAB) 3.5 μL proteinase K (20.2 mg mL^{-1}) and incubated horizontally at 37°C for 45 min, next 80 μL of 20% SDS was added and mixed by inversion for several times with further incubation at 60°C for 1 h. The sample in each tube was mixed thoroughly every 15 min. The particles were collected by centrifugation (17,000 g) for 5 min. The supernatant was transferred into clean tubes and was mixed with equal quantity of phenol chloroform and isoamyl alcohol (25:24:1) and extracted three times. DNA was precipitated with 0.7 volume isopropanol, the pellet was washed with 70% ethanol. Crude DNA pellets were dried and dissolved in 50 μL of TE buffer (10 mM Tris-HCl, 1 mM sodium EDTA, pH 8.0). Metagenomic DNA was quantified using Qubit® 2.0 Fluorometer. Half of total metagenomic DNA from the

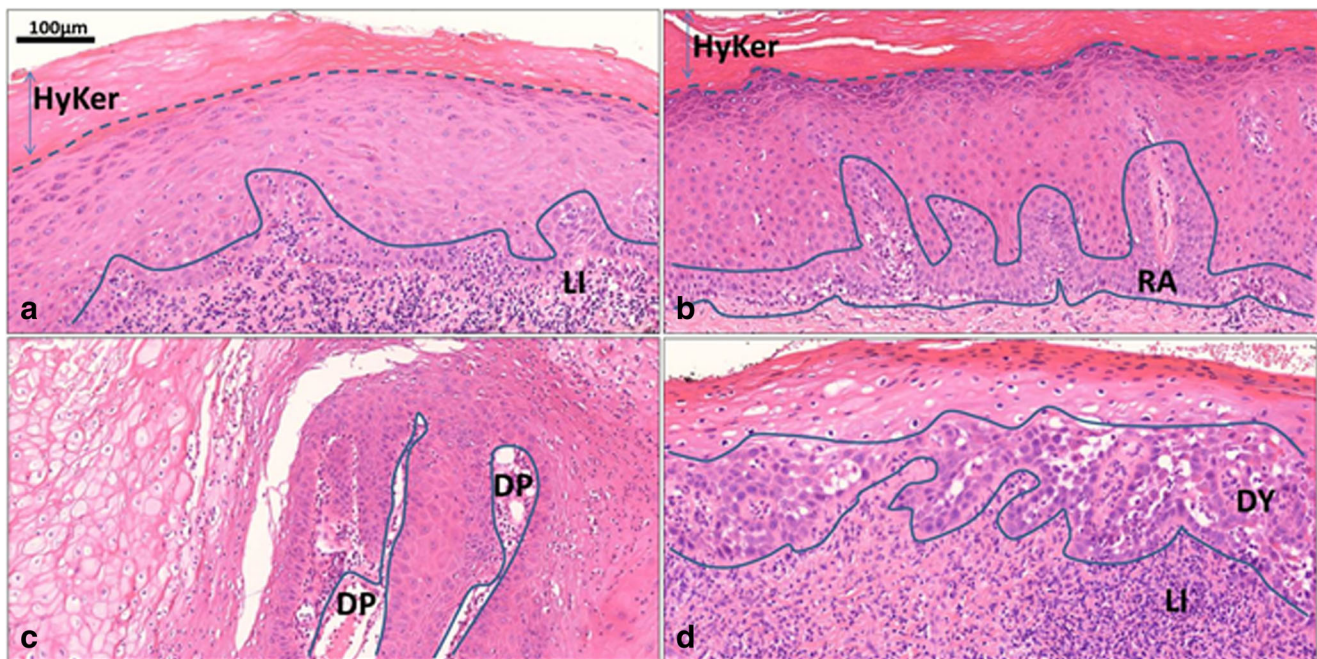

Fig. 1 Representative pictures from OPMD tissue samples OPMD tissue samples with marked hyperkeratosis (**a**, **b** – HyKer), acanthosis and lichenoid infiltrate (**a**, **d** – LI). Occasionally there was a marked verrucous hyperplasia with elongated dermal papillae (**c** – DP). Note

the regenerative basal cell changes (**b** – RA/regenerative atypia/), in contrast to mild dysplasia (**d** – DY) with focal acantholysis /HE; OM 112×/

Fig. 2 Distribution of taxonomic domains Significant differences were not found in the distributions of taxonomic domains between the healthy tissue and the OPMD lesion. 6.78% of bacterial domains were detected in healthy area compared 6.87% of bacterial domains in white lesions of oral mucosa



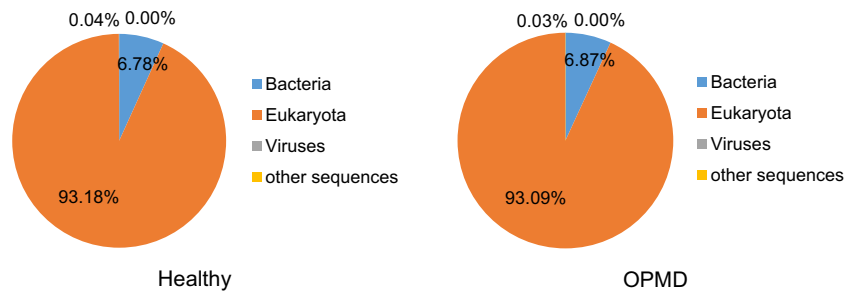

healthy and lesion samples were pooled and stored at -20°C for sequencing.

Library Preparation and Sequencing

Ion Torrent PGM Fragment libraries of 200 nt were generated according to the appropriate protocols (Ion Torrent PGM, Life Tech, USA). 1 μg pooled metagenomic DNA from each sample was used for library preparation for each sample. DNA shearing and end-repair was achieved by Ion Xpress™ Plus Fragment Library Kit, and DNA Purification was carried out by PureLink PCR Purification Kit (Thermo Fisher Scientific, MA). Adapter ligation and nick translation were performed by Ion Shear Plus Reagents Kit (Thermo Fisher Scientific, MA). Size selection was performed in 2% agarose gel to enrich the 300–350 nt fragments then library amplification was achieved by using Platinum® PCR SuperMix (Thermo Fisher Scientific, MA). ION Library TaqMan qPCR was used for quantitation and Ion Xpress Template 200 ePCR kit was used for the emulsion PCR. Sequencing was performed on Ion Torrent Personal Genome Machine™ using Ion 318 chip. Ion Torrent Personal Genome Machine™ sequencing resulted 872,798 sequence

reads for sample 1 (control) with an average read length of 219 ± 71 bases and 644,200 sequence reads for sample 2 (diseased) with an average read length of 220 ± 72 bases.

Quality Assurance

The MG-RAST software performs a QC (quality control) and an automatic normalization of the FASTQ sequence. For the taxonomical analyses, maximum e-value cut-off of 10^{-15} , minimum percent identity cut-off 90% and minimum alignment length cut-off 40 nt settings were applied. The overall community composition was determined using the M5nr database. Hits for the eukaryotic data were removed and relative abundance of the bacterial data was calculated.

Swab Sample Collection

We used cotton swabs for collecting bacterial samples. Two individual samples were taken from each patient, one from the surface of the lesion, and another one from the ipsilateral healthy (non-involved) mucosa. The swabs were rolled 4 times over the chosen areas. Then the swabs were placed in anaerobic

Fig. 3 Bacterial diversity a Metagenome sequencing revealed that the bacterial diversity in the OPMD biopsies was higher compared to the healthy oral mucosa. Within the Bacteria domain *Firmicutes*, *Fusobacteria*, *Proteobacteria*, *Actinobacteria*, *Bacteroidetes* phyla were present in the healthy oral mucosa. In the OPMD biopsies the same phyla were identified in descending order of relative abundance; however, two additional phyla, *Fibrobacteres* and *Spirochaetes* were observed, too. **b** Metagenome sequencing detected 18 different bacterial species in healthy tissue and 43 species in the OPMD lesion. Eight bacterial species were detected in both samples



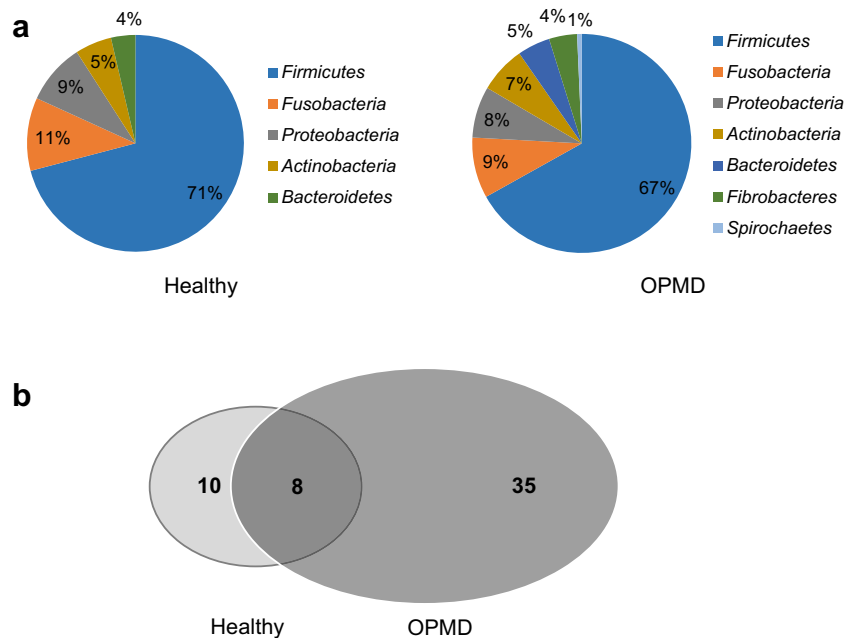

transport medium (AnaerobeSystems, CA) and sent immediately to the Institute of Clinical Microbiology, University of Szeged, for *Fusobacterium nucleatum* cultivation.

Fusobacterium nucleatum qPCR

DNA templates for qPCR were prepared from the undiluted BHI suspensions of the oral swabs by the QiAmp Stool Mini DNA Kit (Qiagen, Germany) as recommended by the supplier. Subsequent quantitative RT-PCRs for *Fusobacterium nucleatum* were done in StepOne RT-PCR instrument (Invitrogen, CA) using 5 µL Brilliant II master mix (Agilent), primers FnucF CTTAGGAATGAGACAGAGATG and FnucR TGATGGTAACATACGAAAGG 0.2 µL (35 pmole/µL) each, 1 µL of template sample and the following cycling conditions: starting denaturation and hot start activation 95 °C 10 min, 95 °C 15 s, 56 °C 15 s and 72 °C 30 s, 40×; and a melting curve from 72 °C to 95 °C [37] CFUs were calculated comparing the

means of threshold cycles to ones of a *F. nucleatum* 10-fold serial dilution samples prepared with the same kit.

Data Analysis

For the comparison of the numerical data, the Mann-Whitney U test was used in SPSS 21.0 (IBM, NY).

Results

Sample selection was based on the histological analysis of oral potentially malignant disorder. Figure 1 shows representative pictures of the OPMD tissue samples with marked hyperkeratosis, acanthosis and lichenoid infiltration. Table 1. describes the brief medical history of selected patients (Selection criteria has been found in Materials and methods). Detailed histological classification summarized in Table 2.

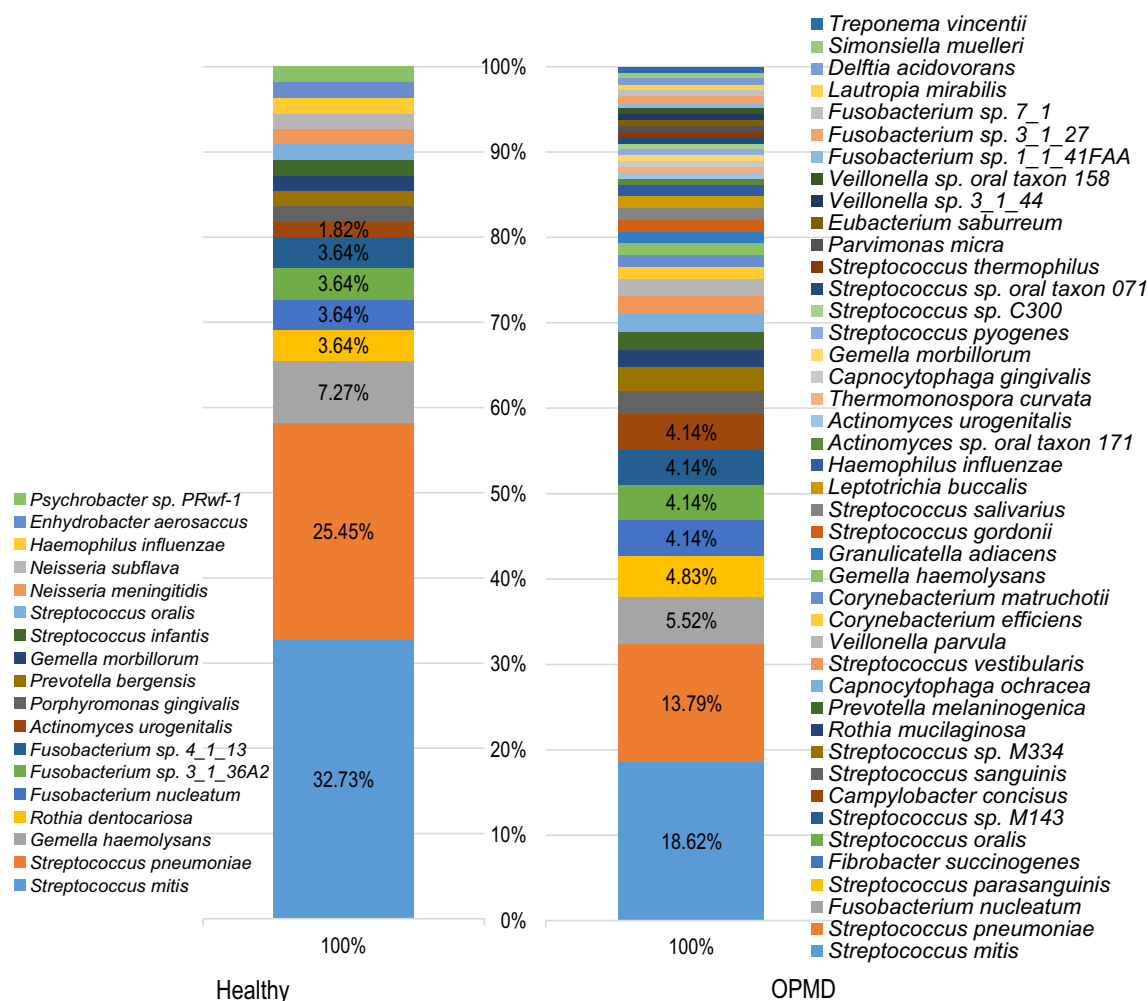

Fig. 4 Comparison of the detected bacterial species Metagenome sequencing detected 18 different bacterial species in healthy tissue and 43 species in the OPMD lesion

First, we determined the ratio of bacterial DNA in our sample. As punch biopsy samples contain a high amount of human tissue, this step helped us to define the limitation of the study. In healthy oral mucosa samples, 6.78% of the sequence reads were annotated to the domain *Bacteria*. The ratio of bacterial sequences was similar (6.87%) in the pooled OPMD DNA samples (Fig. 2).

Metagenome sequencing revealed that the bacterial diversity in the OPMD biopsies was higher compared

to the healthy oral mucosa. Within the *Bacteria* domain *Firmicutes*, *Fusobacteria*, *Proteobacteria*, *Actinobacteria*, *Bacteroidetes* phyla were present in the healthy oral mucosa. In the OPMD biopsies the same phyla, i.e. *Firmicutes*, *Fusobacteria*, *Proteobacteria*, *Actinobacteria* and *Bacteroidetes* were identified in descending order of relative abundance; however, two additional phyla, *Fibrobacteres* and *Spirochaetes* were observed, too (Fig. 3a).

Table 3 Comparison of bacterial diversity in the healthy mucosa and the OPMD lesion

| Species | Phylum | Healthy | OPMD |
|---|----------------|---------|--------|
| <i>Streptococcus mitis</i> | Firmicutes | 32,73% | 18,62% |
| <i>Streptococcus pneumoniae</i> | Firmicutes | 25,45% | 13,79% |
| <i>Gemella haemolysans</i> | Firmicutes | 7,27% | 1,38% |
| <i>Rothia dentocariosa</i> | Actinobacteria | 3,64% | 0,021 |
| <i>Fusobacterium nucleatum</i> | Fusobacteria | 3,64% | 5,52% |
| <i>Actinomyces urogenitalis</i> | Actinobacteria | 1,82% | 0,69% |
| <i>Streptococcus oralis</i> | Firmicutes | 1,82% | 4,14% |
| <i>Haemophilus influenzae</i> | Proteobacteria | 1,82% | 1,38% |
| <i>Fusobacterium</i> sp. 3_1_36A2 | Fusobacteria | 3,64% | 0 |
| <i>Fusobacterium</i> sp. 4_1_13 | Fusobacteria | 3,64% | 0 |
| <i>Porphyromonas gingivalis</i> | Bacteroidetes | 1,82% | 0 |
| <i>Prevotella bergensis</i> | Bacteroidetes | 1,82% | 0 |
| <i>Gemella morbillorum</i> | Firmicutes | 1,82% | 0 |
| <i>Streptococcus infantis</i> | Firmicutes | 1,82% | 0 |
| <i>Neisseria meningitidis</i> | Proteobacteria | 1,82% | 0 |
| <i>Neisseria subflava</i> | Proteobacteria | 1,82% | 0 |
| <i>Enhydrobacter aerosaccus</i> | Proteobacteria | 1,82% | 0 |
| <i>Psychrobacter</i> sp. PRwf-1 | Proteobacteria | 1,82% | 0 |
| <i>Streptococcus parasanguinis</i> | Firmicutes | 0 | 4,83% |
| <i>Fibrobacter succinogenes</i> | Fibrobacteres | 0 | 4,14% |
| <i>Streptococcus</i> sp. M143 | Firmicutes | 0 | 4,14% |
| <i>Campylobacter concisus</i> | Proteobacteria | 0 | 4,14% |
| <i>Streptococcus sanguinis</i> | Firmicutes | 0 | 2,76% |
| <i>Streptococcus</i> sp. M334 | Firmicutes | 0 | 2,76% |
| <i>Prevotella melaninogenica</i> | Bacteroidetes | 0 | 2,07% |
| <i>Capnocytophaga ochracea</i> | Bacteroidetes | 0 | 2,07% |
| <i>Streptococcus vestibularis</i> | Firmicutes | 0 | 2,07% |
| <i>Veillonella parvula</i> | Firmicutes | 0 | 2,07% |
| <i>Rothia mucilaginosa</i> | Actinobacteria | 0 | 2,07% |
| <i>Corynebacterium efficiens</i> | Actinobacteria | 0 | 1,38% |
| <i>Corynebacterium matruchotii</i> | Actinobacteria | 0 | 1,38% |
| <i>Granulicatella adiacens</i> | Firmicutes | 0 | 1,38% |
| <i>Streptococcus gordonii</i> | Firmicutes | 0 | 1,38% |
| <i>Streptococcus salivarius</i> | Firmicutes | 0 | 1,38% |
| <i>Leptotrichia buccalis</i> | Fusobacteria | 0 | 1,38% |
| <i>Actinomyces</i> sp. oral taxon 171 | Actinobacteria | 0 | 0,69% |
| <i>Thermomonospora curvata</i> | Actinobacteria | 0 | 0,69% |
| <i>Capnocytophaga gingivalis</i> | Bacteroidetes | 0 | 0,69% |
| <i>Gemella morbillorum</i> | Firmicutes | 0 | 0,69% |
| <i>Streptococcus pyogenes</i> | Firmicutes | 0 | 0,69% |
| <i>Streptococcus</i> sp. C300 | Firmicutes | 0 | 0,69% |
| <i>Streptococcus</i> sp. oral taxon 071 | Firmicutes | 0 | 0,69% |
| <i>Streptococcus thermophilus</i> | Firmicutes | 0 | 0,69% |
| <i>Parvimonas micra</i> | Firmicutes | 0 | 0,69% |
| <i>Eubacterium saburreum</i> | Firmicutes | 0 | 0,69% |
| <i>Veillonella</i> sp. 3_1_44 | Firmicutes | 0 | 0,69% |
| <i>Veillonella</i> sp. oral taxon 158 | Firmicutes | 0 | 0,69% |
| <i>Fusobacterium</i> sp. 1_1_41FAA | Fusobacteria | 0 | 0,69% |
| <i>Fusobacterium</i> sp. 3_1_27 | Fusobacteria | 0 | 0,69% |
| <i>Fusobacterium</i> sp. 7_1 | Fusobacteria | 0 | 0,69% |
| <i>Lautropia mirabilis</i> | Proteobacteria | 0 | 0,69% |
| <i>Delftia acidovorans</i> | Proteobacteria | 0 | 0,69% |
| <i>Simonsiella muelleri</i> | Bacteroidetes | 0 | 0,69% |
| <i>Treponema vincentii</i> | Spirochaetes | 0 | 0,69% |

On the species level, 18 bacterial species were detected in the healthy tissue, 35 species were unique for the OPMD lesions and eight bacterial species were detected both in healthy oral mucosa and the OPMD biopsy samples (Fig. 3b). Metagenome sequencing showed markedly increased bacterial diversity in the OPMD tissue samples. Analysis of bacterial species detected 2.38 fold increasing in diversity of the OPMD lesions (Fig. 4, Table 3).

Based on the data of metagenome sequencing, the relative abundance of *Streptococcus* sp. did not show significant difference between the healthy tissue and the OPMD lesions: it was 61.82% in healthy tissue and 58.62% in OPMD, respectively (Fig. 5a) However, the relative abundance of the *Streptococcus mitis* was found to be dramatically decreased in OPMD: it was only 18.62%, compared to 32.73% in the healthy tissue (Fig. 5b). Moreover, examining all *Streptococcus* species their prevalence in the OPMD lesions was determined to be more diverse compared to the healthy tissue (Table 3).

According to the results of metagenome sequencing, the ratio of *Fusobacterium nucleatum* was higher in the OPMD lesions (5.52%), compared to the healthy tissue (3.64%) (Fig. 6). Relative abundance of *Fusobacterium nucleatum* (5.52%) and *Streptococcus oralis* (4.14%) bacteria were identified in a larger portion among the overlapping bacteria in OPMD while 3.64 and 1.82% were observed in healthy tissue, respectively). The abundances of the species *Gemella haemolysans* (1.38%), and the above mentioned *S. mitis* (18.62%) decreased markedly in OPMD as compared to the healthy tissue (7.27% and 32.73%) (Table 3).

35 different bacterial species has been found in the OPMD lesions which has not been presented in the healthy tissue, e.g., *Streptococcus parasanguinis*, *Fibrobacter succinogenes*, *Campylobacter concisus*, *Streptococcus sanguinis*, *Rothia mucilaginosa*, *Prevotella melaninogenica*, *Capnocytophaga ochracea*, *Streptococcus vestibularis*, *Veillonella parvula*, *Corynebacterium efficiens*, *Corynebacterium matruchotii*, *Granulicatella adiacens*, *Streptococcus gordonii*, *Streptococcus salivarius*, *Leptotrichia buccalis*, *Thermomonospora curvata*, *Capnocytophaga gingivalis*, *Streptococcus pyogenes* *Streptococcus thermophiles*, *Parvimonas micra*, *Eubacterium saburreum*, *Lautropia mirabilis*, *Delftia acidovorans*, *Simonsiella muelleri*, *Treponema vincentii*, etc., in descending order of the abundances.

As *F. nucleatum* was implicated in carcinogenesis in several cancers [38], we verified the results of metagenome sequencing by *F. nucleatum*-specific qPCR. As Fig. 7 shows, the number of bacteria (CFUs) is significantly higher ($P < 0.0001$) in samples taken from OPMD lesions than in those from the healthy mucosa. This difference is remarkable, even when one considers the high inter-individual variability of the samples.

Discussion

It was suggested that OPMD was frequently associated with alcohol and tobacco consumption, and affected mainly males in their fifties, but the practice shows that

Fig. 5 Ratio of Streptococci in the mucosal lesion **a** The ratio of Streptococci to all oral bacteria was not significantly different in the healthy tissue compared to the OPMD lesion. **b** The ratio of *Streptococcus mitis* dramatically decreased in the OPMD, as compared to the healthy tissue

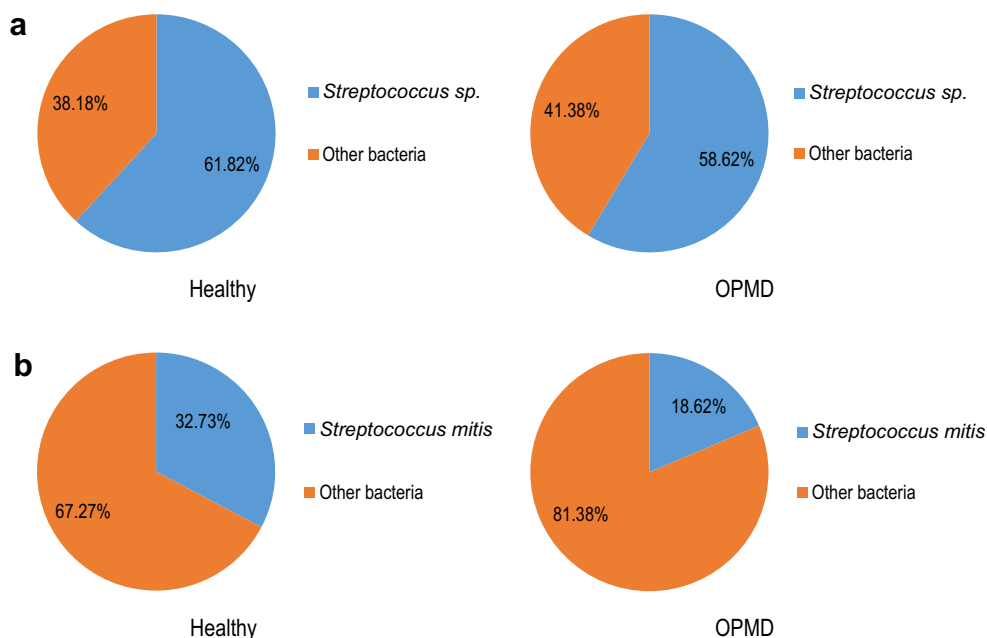

Fig. 6 *Fusobacterium nucleatum* in the mucosal lesion
The ratio of *Fusobacterium nucleatum* was markedly increased in the OPMD lesions, as compared to the healthy tissue detected by metagenome sequencing



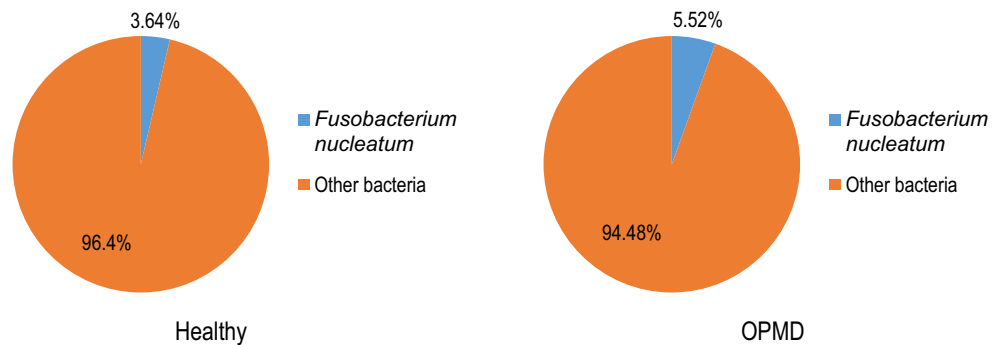

a much wider variety of patients are affected [1, 3]. Accordingly, we included a wide range of patients in our sample, without strict limitations on age or sex.

In our study we compared the microbiome and microbiota of healthy and the OPMD tissues of oral cavity.

The association of *Fusobacterium nucleatum* with oral carcinoma was documented [38, 39]. Moreover, it was suggested that distinct subspecies of *F. nucleatum*, such as *F. nucleatum subsp. polymorphum* and *F. nucleatum subsp. vincentii*, may play an etiopathogenetic role in oral carcinogenesis [40]. A study also described the presence of *F. nucleatum* in desquamative gingivitis [41]. However, our report shows the first time the presence of *Fusobacterium nucleatum* in lesion biopsies of OPMD patients.

The finding that *F. nucleatum* is present in OPMD may be exploited to develop a novel therapeutic strategy of distinct oral disorders such as oral lichen planus. In addition, one may speculate that a targeted antibiotic therapy could be beneficial in preventing the development of oral cancer in a subset of OPMD patients.

We observed that the relative abundance of *Streptococcus mitis* decreased dramatically in the pathological niche. Since Streptococci are characteristic components of the oral flora, the quantitative analysis of these bacteria is indispensable for the understanding of pathological processes. Streptococci comprise of a wide

variety of bacterial species that interact with other members of the oral microbiome. It was suggested that *S. mitis* is involved in the maintenance of a healthy oral flora by affecting adhesion and biofilm formation by periodontal pathogens to [42–44].

Therefore, it is an interesting and important finding that the relative abundance of *S. mitis* in the OPMD lesions decreased to nearly the half of the healthy area. This observation may possibly be exploited for therapeutic purposes: similarly to the reconditioning of vaginal *Lactobacillus* balance [45], the restitution of *S. mitis* niche in OPMD could also have beneficial effects [46].

Taken together, we presented evidence for the alteration of microbiome and microbiota of OPMD patients. We detected an increased bacterial diversity in the OPMD lesions compared to the healthy oral mucosa. In addition, decreased relative abundance of *S. mitis* and an increased relative abundance of *F. nucleatum* may play a role in the transition of OPMDs to oral cancer.

Although our study is not suitable to answer the “Chicken or the Egg” problem in all aspects, but we have found that the bacterial colonization of mucosa has already altered in OPMD tissues. These observations may form the basis of novel therapeutic approaches preventing oral carcinogenesis in a subset of patients with OPMD.

Acknowledgements This work was in part supported by the National Research, Development and Innovation Fund of Hungary, financed under the NKFI-6-K funding scheme (11493 project), GINOP-2.3.2-15-2016-00015, János Bolyai Research Scholarship of the Hungarian Academy of Sciences and GINOP 2.3.2-15-2016-00011.

Compliance with Ethical Standards

Conflict of Interest No potential conflict of interest was reported by the authors.

Ethical Approval The study protocol conformed to the Declaration of Helsinki in all respects and was approved by the Institutional Ethics Committee of the University of Szeged (No. 3161).

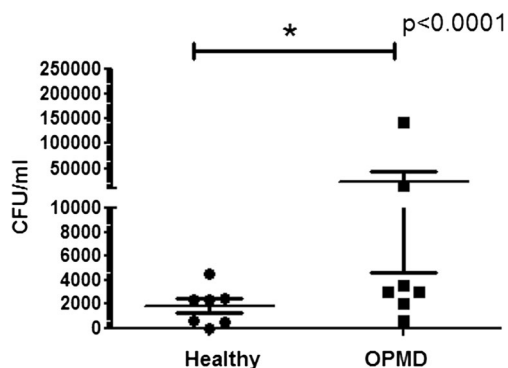

Fig. 7 *Fusobacterium nucleatum*-specific PCR of the healthy tissue and the OPMD OPMD showed significantly higher colonization by *F. nucleatum* compared to healthy mucosa

References

- Morse DE, Psoter WJ, Cleveland D et al (2007) Smoking and drinking in relation to oral cancer and oral epithelial dysplasia. *Cancer Causes Control* 18(9):919–929
- Jepsen SA, Clossmann JJ (2008) The insidious nature and presentation of oral squamous cell carcinoma in the low-risk population. *Gen Dent* 56(1):78–82
- Llewellyn CD, Linklater K, Bell J et al (2003) Squamous cell carcinoma of the oral cavity in patients aged 45 years and under: a descriptive analysis of 116 cases diagnosed in the South East of England from 1990 to 1997. *Oral Oncol* 39(2):106–114
- Nagy KN, Sonkodi I, Szöke I et al (1998) The microflora associated with human oral carcinomas. *Oral Oncol* 34(4):304–308
- Sarode SC, Sarode GS, Tupkari JV (2012) Oral potentially malignant disorders: precisising the definition. *Oral Oncol* 48(9):759–760
- van der Waal I (2009) Potentially malignant disorders of the oral and oropharyngeal mucosa; terminology, classification and present concepts of management. *Oral Oncol* 45(4–5):317–323
- Sonkodi I (2009) *Oral and Maxillofacial medicine*. Semmelweis Publisher, Budapest
- Silverman S Jr, Gorsky M (1997) Proliferative verrucous leukoplakia. A follow-up study of 54 cases. *Oral Surg Oral Med Oral Pathol Oral Radiol Endod* 84(2):154–157
- Fehér E, Gáll T, Murvai M et al (2009) Investigation of the occurrence of torque tenovirus in malignant and potentially malignant disorders associated with human papillomavirus. *J Med Virol* 81(11):1975–1981
- Fehér E, Kardos G, Gáll T et al (2011) Comparison of diversity of torque teno virus 1 in different mucosal tissues and disorders. *Acta Microbiol Immunol Hung* 58(4):319–337
- Kis A, Fehér E, Gáll T et al (2009) Epstein-Barr virus prevalence in oral squamous cell cancer and in potentially malignant oral disorders in an eastern Hungarian population. *Eur J Oral Sci* 117(5):536–540
- Wu L, Feng J, Shi L et al (2013) Candidal infection in oral leukoplakia: a clinicopathologic study of 396 patients from eastern China. *Ann Diagn Pathol* 17(1):37–40
- Hebbar PB, Pai A, D S. (2013) Mycological and histological associations of Candida in oral mucosal lesions. *J Oral Sci* 55(2):157–160
- Dilhari A, Weerasekera MM, Siriwardhana A et al (2016) Candida infection in oral leukoplakia: an unperceived public health problem. *Acta Odontol Scand* 74(7):565–569
- Gainza-Cirauqui ML, Nieminen MT, Novak Frazer L et al (2013) Production of carcinogenic acetaldehyde by *Candida albicans* from patients with potentially malignant oral mucosal disorders. *J Oral Pathol Med* 42(3):243–249
- Bakri MM, Cannon RD, Holmes AR et al (2014) Detection of *Candida albicans* ADH1 and ADH2 mRNAs in human archival oral biopsy samples. *J Oral Pathol Med* 43(9):704–710
- Kazanowska-Dygdala M, Duś I, Radwan-Oczko M (2016) The presence of *helicobacter pylori* in oral cavities of patients with leukoplakia and oral lichenplanus. *J Appl Oral Sci* 24(1):18–23
- Mizuki H, Kawamura T, Nagasawa D (2015) In situ immunohistochemical detection of intracellular mycoplasma salivarium in the epithelial cells of oral leukoplakia. *J Oral Pathol Med* 44(2):134–144
- Meisel P, Holtfreter B, Biffar R et al (2012) Association of periodontitis with the risk of oral leukoplakia. *Oral Oncol* 48(9):859–863
- Hu X, Zhang Q, Hua H et al (2016) Changes in the salivary microbiota of oral leukoplakia and oral cancer. *Oral Oncol* 56:e6–e8
- Hernandez BY, Zhu X, Goodman MT et al (2017) Betel nut chewing, oral premalignant lesions, and the oral microbiome. *PLoS One* 12(2):e0172196
- Srinivas K, Aravinda K, Ratnakar P et al (2011) Oral lichen planus – Review on etiopathogenesis. *Natl J Maxillofac Surg* 2(1):15–16
- Payeras MR, Cherubini K, Figueiredo MA et al (2013) Oral lichen planus: focus on etiopathogenesis. *Arch Oral Biol* 58(9):1057–1069
- Georgakopoulou EA, Achtari MD, Achtaris M et al (2012) Oral lichen planus as a preneoplastic inflammatory model. *J Biomed Biotechnol* 2012:759626
- Roopashree MR, Gondhalekar RV, Shashikanth MC et al (2010) Pathogenesis of oral lichen planus—a review. *J Oral Pathol Med* 39(10):729–734
- Gorouhi F, Davari P, Fazel N (2014) Cutaneous and mucosal lichen planus: a comprehensive review of clinical subtypes, risk factors, diagnosis, and prognosis. *ScientificWorld Journal* 2014:742826
- Bäckman K, Jontell M (2007) Microbial-associated oral lichenoid reactions. *Oral Dis* 13(4):402–406
- Taghavi Zenouz A, Mehdipour M, Jafari Heydarlou M et al (2010) Relationship between Lichen Planus and *Helicobacter pylori* Infection. *J Dent Res Dent Clin Dent Prospects* 4(1):17–20
- Attia EA, Abdel Fattah NS, Abdella HM (2010) Upper gastrointestinal findings and detection of *helicobacter pylori* in patients with oral lichen planus. *Clin Exp Dermatol* 35(4):355–360
- Pourshahidi S, Fakhri F, Ebrahimi H et al (2012) Lack of association between *helicobacter pylori* infection and oral lichen planus. *Asian Pac J Cancer Prev* 13(5):1745–1747
- Izol B, Karabulut AA, Biyikoglu I et al (2010) Investigation of upper gastrointestinal tract involvement and H. Pylori presence in lichen planus: a case-controlled study with endoscopic and histopathological findings. *Int J Dermatol* 49(10):1121–1126
- Hulimavu SR, Mohanty L, Tondikulam NV et al (2014) No evidence for *Helicobacter pylori* in oral lichen planus. *J Oral Pathol Med* 43(8):576–578
- Boorghani M, Gholizadeh N, Taghavi Zenouz A et al (2010) Oral lichen planus: clinical features, etiology, treatment and management; a review of literature. *J Dent Res Dent Clin Dent Prospects* 4(1):3–9
- Ertugrul AS, Arslan U, Dursun R et al (2013) Periodontopathogen profile of healthy and oral lichen planus patients with gingivitis or periodontitis. *Int J Oral Sci* 5(2):92–97
- El-Naggar AK, Chan JKC, Takata T, Grandis JR, Slootweg PJ (2017) Tumours of the oral cavity and mobile tongue In: The fourth edition of the head and neck World Health Organization blue book: editors' perspectives. *Hum Pathol* 66:10–12
- Sharma PK, Capalash N, Kaur J (2007) An improved method for single step purification of metagenomic DNA. *Mol Biotechnol* 36(1):61–63
- Periasamy S, Chalmers NI, Du-Thumm L et al (2009) *Fusobacterium nucleatum* ATCC 10953 requires *Actinomyces naeslundii* ATCC 43146 for growth on saliva in a three-species community that includes *Streptococcus oralis* 34. *Appl Environ Microbiol* 75(10):3250–3257
- Rubinstein MR, Wang X, Liu W et al (2013) *Fusobacterium nucleatum* promotes colorectal carcinogenesis by modulating E-cadherin/ β -catenin signaling via its FadA adhesion. *Cell Host Microbe* 14(2):195–206
- Schmidt BL, Kuczynski J, Bhattacharya A et al (2014) Changes in abundance of oral microbiota associated with oral cancer. *PLoS One* 9(6):e98741
- Al-Hebshi NN, Nasher AT, Maryoud MY et al (2017) Inflammatory bacteriome featuring *fusobacterium nucleatum* and *Pseudomonas aeruginosa* identified in association with oral squamous cell carcinoma. *Sci Rep* 7(1):1834
- Arduino PG, Romano F, Sasia D et al (2017) Subgingival microbiota in white patients with Desquamative gingivitis: a cross-sectional study. *J Periodontol* 88(7):643–650
- Kreth J, Merritt J, Qi F (2009) Bacterial and host interactions of oral streptococci. *DNA Cell Biol* 28(8):397–403

43. Van Hoogmoed CG, Geertsema-Doornbusch GI, Teughels W et al (2008) Reduction of periodontal pathogens adhesion by antagonistic strains. *Oral Microbial Immunol* 23(1):43–48
44. Standar K, Kreikemeyer B, Redanz S et al (2010) Setup of an in vitro test system for basic studies on biofilm behavior of mixed-species cultures with dental and periodontal pathogens. *PLoS One* 5(10):e13135
45. Otsuki K, Imai N (2017) Effects of lactoferrin in 6 patients with refractory bacterial vaginosis. *Biochem Cell Biol* 95(1):31–33
46. Klarić M, Mandić V, Lovrić S, e al. (2017) Antimicrobial efficacy of probiotic-containing toothpastes: an in vitro evaluation. *Med Glas (Zenica)* 14(1):16–24