REVIEW

# Advances in Laparoscopic and Robotic Gastrectomy for Gastric Cancer

Sheng-Han Tsai<sup>1,4</sup> • Chien-An Liu<sup>2,4</sup> • Kuo-Hung Huang<sup>3,4,5</sup> • Yuan-Tzu Lan<sup>4,6</sup> • Ming-Huang Chen<sup>4,7</sup> • Yee Chao<sup>4,7</sup> • Su-Shun Lo<sup>4,8</sup> • Anna Fen-Yau Li<sup>4,9</sup> • Chew-Wun Wu<sup>3,4</sup> • Shih-Hwa Chiou<sup>5,10,11</sup> • Muh-Hwa Yang<sup>5,7</sup> • Yi-Ming Shyr<sup>3,4</sup> • Wen-Liang Fang<sup>3,4</sup>

Received: 15 October 2015 / Accepted: 12 October 2016 / Published online: 17 October 2016 © Arányi Lajos Foundation 2016

Abstract Robot-assisted gastrectomy has been reported to be a safe alternative to both conventional laparoscopy and the open approach for treating early gastric carcinoma. Currently, there are a limited number of published reports on this technique in the literature. We assessed the current status of robotic and laparoscopic surgery in the treatment of gastric cancer and compared the operative outcomes, learning curves, and oncological outcome of the two approaches. Robotic gastrectomy offers benefits that include increased ease of performing D2 lymph node dissection and reduced blood loss compared with laparoscopic gastrectomy. However, the operative time is longer, and robotic gastrectomy is more costly for the patients. Regarding to the operative and oncological outcomes, there appears to be no significant differences between laparoscopic and robotic gastrectomies after the surgeon overcomes the associated learning curves. Sharing the available knowledge regarding laparoscopic and robotic gastrectomies could shorten these learning curves. For elder patients, minimally invasive surgery that decreases the postoperative recovery time should be considered the preferred

Wen-Liang Fang s821094@hotmail.com

- <sup>1</sup> Department of Urology, Cheng Hsin General Hospital, Taipei City, Taiwan
- <sup>2</sup> Department of Radiology, Taipei Veterans General Hospital, Taipei City, Taiwan
- <sup>3</sup> Division of General Surgery, Department of Surgery, Taipei Veterans General Hospital, No. 201, Sec. 2, Shipai Rd, Beitou District, Taipei City, Taiwan 11217
- <sup>4</sup> School of Medicine, National Yang-Ming University, Taipei City, Taiwan
- <sup>5</sup> Institute of Clinical Medicine, School of Medicine, National Yang-Ming University, Taipei City, Taiwan

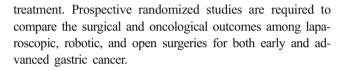

Keywords Laparoscopic  $\cdot$  Robotic  $\cdot$  Lymph node dissection  $\cdot$  Gastric cancer  $\cdot$  Elderly

## Introduction

Laparoscopic gastrectomy (LG) has been reported to be a valid alternative to open surgery for the treatment of early gastric cancers, particularly in Eastern countries. Conventional laparoscopy presents some challenges for surgeons, including a two-dimensional view, an increase in physiologic tremors, limited manipulation, and ergonomic discomfort. These technical issues have limited the application and adoption of laparoscopy for major abdominal surgical procedures, which require a specific surgical-skill set and ability.

- <sup>6</sup> Division of Colon & Rectal Surgery, Department of Surgery, Taipei Veterans General Hospital, Taipei City, Taiwan
- <sup>7</sup> Division of Medical Oncology, Department of Oncology, Taipei Veterans General Hospital, Taipei, Taiwan
- <sup>8</sup> National Yang-Ming University Hospital, Yilan City, Taiwan
- <sup>9</sup> Department of Pathology, Taipei Veterans General Hospital, Taipei City, Taiwan
- <sup>10</sup> Department of Medical Research and Education, Taipei Veterans General Hospital, Taipei City, Taiwan
- <sup>11</sup> Institute of Pharmacology, National Yang-Ming University, Taipei City, Taiwan



Robotic technology can overcome most of the challenges of conventional laparoscopy, because it provides the surgeon with an advanced system for viewing and manipulation, and it eliminates physiologic tremors by using a computerized mechanical interface. Additionally, the articulated tools (the EndoWristTM System) provide seven degrees of freedom to reproduce the movements of the human hand inside the abdominal cavity, thus facilitating manipulation. Furthermore, the robotic console reduces ergonomic discomfort, enabling the surgeon to maintain a comfortable position for many hours if needed. All of these technical advantages are very important for improving the quality of minimally invasive surgery, particularly for longer and more complex procedures. The first experiences with robotic gastrectomy (RG) were published by Giulianotti et al. and Hashizume and Sugimachi in 2003 [1-3]. Retrospective analyses, metaanalyses and reviews confirmed the safety and feasibility of using RG for lymphadenectomies in the treatment of gastric cancer [4, 5]. However, no long-term oncological follow-up data are available for these reports.

## Learning Curve

It has been reported that RG requires a shorter learning curve than LG [6–9]; however, most of the published articles report data for surgeons who were already experts at performing LG. In our institution, the surgeon who began performing RG was still learning to perform LG. Our results showed that once the surgeon overcame the learning curves, the operative outcomes for LG and RG were similar. The experience gained from performing RG may decrease the learning period for LG [10]. We believe that LG and RG could be learned at the same time, thereby shortening the learning periods for both procedures. With the aid of robotic arms, surgeons who are already well trained in open and laparoscopic techniques could easily make the transition to performing robotic surgery, and the learning period could reduced. It is possible that an experienced surgeon could transition directly from open gastrectomy (OG) to RG easily after a few experiences with LG.

#### **Indications for LG and RG**

The indication for LG is limited to early gastric cancer because it is more difficult to perform D2 lymph node dissection with LG than with open surgery. Only a small number of series have been reported, and they found no differences in tumor recurrence or survival between OG and LG in advanced gastric cancer cases [11–15]. To date, three published prospective and randomized studies have compared the outcomes of LG and OG with D2 lymph node dissections for the treatment of advanced gastric cancer; these studies took place in Korea (KLASS 02), Japan (JLSSG 0901) and China (CLASS 01) [16]. We believe these results may provide strong evidence regarding whether minimally invasive surgery is oncologically adequate for treating advanced gastric cancers. In the future, prospective randomized studies should compare the operative and oncological outcomes of OG versus RG, or LG versus RG, for advanced gastric cancers.

## Lymphadenectomy

D2 lymph node dissections have been proven to have survival benefits in advanced gastric cancer cases [17]. Currently, D2 lymph node dissections are widely accepted as the standard procedure for gastric cancer surgery. However, in LG, D2 lymph node dissections require a long learning curve and are not routinely performed. The use of robotic instruments with articulation allows surgeons to perform D2 lymph node dissections more easily than with laparoscopic instruments [4, 18, 19]. The technical advantages offered by robotic surgery may help to standardize minimally invasive D2lymphadenectomies and enable surgeons to perform these procedures routinely in their clinical practice.

The critical points in lymph node dissections during gastric cancer surgeries include the suprapancreatic (7, 8a, 9) and the infrapyloric (6) areas, which are also the most frequent sources of intraoperative bleeding [20, 21]. Although dissection of the station 14v lymph node has been excluded in the latest edition of Japanese Classification [22], the possibility of s station-14v metastasis is increased in patients with lymph node metastasis in station 6, and the removal of 14v can still be beneficial.

In patients who require a splenic hilum lymph node dissection, the risk of bleeding is quite high and a splenectomy may be required if a vascular injury occurs during the lymph node dissection. With the aid of a robotic system, it is easier to dissect along the major vessels than when performing laparoscopic surgery; thus robotic systems may be helpful with dissections near the splenic hilum.

Recently, Kim et al. [23] published their experience with the use of indocyanine green (ICG) in a fluorescent iodized emulsion for intraoperative sentinel lymph node (SLN) imaging in robotic gastrectomy. The ICG component served as a vital dye and enabled intraoperative SLN navigation using near-infrared (NIR) imaging during the RG. With the aid of NIR imaging following the ICG injection, robotic surgeons could more easily and precisely localize the margin of the lymph nodes during lymph node dissections.

Recently, Lee et al. [24] reported that the benefits of a robotic approach during distal subtotal gastrectomies with D2 lymphadenectomies were more evident in patients with high BMIs than in those with normal BMIs, particularly in terms of blood loss and the consistency of the lymphadenectomy quality. The researchers concluded that robotic surgery

could be an effective alternative to conventional laparoscopic surgery for treating gastric cancer patients with high BMIs.

#### **Intracorporeal and Extracorporeal Anastomosis**

Extracorporeal anastomoses in cases of gastroduodenostomy, gastrojejunostomy, and esophagojejunostomy have been reported following laparoscopic gastrectomies; however, high-BMI patients require a significantly larger skin incision for an extracorporeal anastomosis compared with low-BMI patients. As a result, in Western countries that have a greater number of high-BMI patients, intracorporeal anastomoses generally preferred to extracorporeal anastomoses [25–30].

With the aid of robotic instruments, it is easier to perform an intracorporeal anastomosis in an RG than in an LG, especially in Roux-en-Y gastrojejunostomies and esophagojejunostomies. Surgeons perform an intracorporeal anastomosis with confidence using robotic instruments. For an extracorporeal anastomosis, the disadvantages include the larger skin incision of the mini-laparotomy, the lack of adequate vision and the excessive traction on the serosa of the stomach and intestines, which can cause serosal tears and bleeding. Therefore, as long as the surgeons are able to perform the anastomosis safely, an intracorporeal anastomosis would be the preferred choice following a gastrectomy.

For a total gastrectomy, it is technically difficult to perform a purse-string suture on the esophageal stump in conventional laparoscopy. In RG, a hand-sewn purse-string suture of the esophageal stump can easily be performed with the assistance of robotic instruments; consequently, the surgeon could perform an esophagojejunostomy using a circular stapler, just as in open surgery.

Moreover, the use of robotic instruments could enable the surgeon to transition more easily from an extracorporeal anastomosis to an intracorporeal anastomosis than when using conventional laparoscopic instruments.

## **Perioperative Outcomes**

Regarding the perioperative outcomes, the recent significant literature and issues pertaining to G and RG are still under debate. The current issues regarding RG and LG focus on the primary outcomes of the two surgical techniques. Our previous studies [31] showed that the use of the robotic procedure for gastrectomies can provided a more extensive retrieval of lymph nodes after dissection compared with laparoscopic procedures. However, the medical cost of RG is higher than that of LG. RG also results in less blood loss compared with traditional LG, although the operation time is longer in robotic procedures than in laparoscopic procedures. There were no differences in post-operative morbidity between the

two procedures. However, after the learning curves for the two approaches are overcome, LG and RG have similar operative outcomes [10].

Hyun et al. [32] reported a meta-analysis of 9 articles that include a total of 7200 patients. The results showed that there were no significant differences in the peri-operative blood loss between RG and LG. The patients who underwent RG had a relatively shorter hospital stay than those who underwent the laparoscopic procedures, but the differences did not reach statistical significance. The results showed a similar incidence of short-term postoperative complications for RG and LG.

Another meta-analysis conducted by Xiong et al. [33] showed that RG was related to a significantly longer operative time than LG. However, there were no differences in the conversion rates, perioperative complications, overall morbidity and post-operative hospital stays between the two approaches.

In summary, RG is comparable to LG in terms of the postoperative length of hospital stay and short-term postoperative morbidity, although RG requires a relatively longer operative time. Further studies should be undertaken to examine the differences in long-term postoperative outcomes and survival between the two approaches.

#### **Oncological Outcomes**

To data, no long-term oncological outcome data have been published in the literature. The published articles [34–37] that compare the oncological outcomes of LG and RG are all short-term and demonstrate no significant difference in survival rates. Further prospective randomized studies comparing the long-term oncological outcomes of LG and RG for both early and advanced gastric cancers are needed.

#### Minimally Invasive Gastrectomy in the Elderly

As life expectancy continues to increase globally, the proportion of patients over 80 years of age who are undergoing gastrectomies for gastric cancer is increasing. Advanced age is frequently associated with significant comorbidity and a limited functional reserve, which are associated with both a higher rate of complications and a longer hospital stay. Kwon et al. [38] reported the surgical outcomes of 99 gastric cancer patients with over 80 years of age who underwent either minimally invasive surgery (19 LGs and 11 RGs) or open surgery (n = 69). In their series, the minimally invasive surgeries demonstrated significantly less blood loss, lower analgesic consumption, faster time to first flatus and soft diet, and a shorter post-operative hospital stay compared with the open surgeries. A multivariate analysis revealed that the type of operation performed had no effect on the occurrence of complications. Furthermore, the 5-year overall and disease-free survival rates for the patients undergoing curative surgery were similar for the minimally invasive surgery and open surgery patients. Therefore, minimally invasive surgery for gastric cancer may be performed safely and maintains the advantages of minimal invasiveness, even in very elderly patients.

Our previous study [39] regarding the surgical outcomes of open surgery for gastric cancer showed that even in early gastric cancer cases, the overall survival rates of elderly patients were significantly worse than those of younger patients after curative surgery. As the global population ages, increasing numbers of very elderly gastric cancer patients will require surgical treatment. Consequently, the oncological outcomes would not be the primary concern for these elderly patients after surgery. For a more rapid postoperative recovery, the indications for minimally invasive surgery for elderly patients should include both early and advanced gastric cancer.

## Conclusions

To date, RG appears to be a valid alternative to either OG or LG for the treatment of early stage gastric carcinomas. The reported results are satisfactory in terms of both the perioperative outcomes and oncological adequacy. The major technical advantages of the robot-assisted approach can best be appreciated during lymph node dissections and in the intracorporeal suturing techniques required during reconstruction. LG and RG could be learned simultaneously to decrease the learning period. However, it is of concern that while RG is more expensive for patients compared with LG, the benefits of RG to the patient might be limited.

The oncologic indications for RG might be extended to include advanced gastric cancers because RG offers technical advantages in lymph node dissections. However, more studies are required to investigate and compare the oncological outcomes of OG, LG and RG for the treatment of advanced gastric cancers. Furthermore, for elderly patients, minimally invasive gastrectomy (including LG and RG) could allow a more rapid postoperative recovery and should be considered the preferred surgical methods.

**Acknowledgments** This research was supported by the Taipei Veterans General Hospital (V104C-071, V104B-005). None of the funding sources had role in the study design, data collection, data analysis and interpretation, or the manuscript writing, or in the decision to submit the manuscript for publication.

#### **Compliance with Ethical Standards**

**Conflict of Interest** All of the authors disclose that there are no financial or personal relationships with other people or organizations that could inappropriately influence their work.

Author Contributions Conception and design: SHT, CAL, KHH, YTL, MHC, YC, SSL, FYL, CWW, SHC, MHY, YMS, WLF; analysis and interpretation of data, drafting the article or revising it critically for important intellectual content: SHT, CAL, KHH, YTL, WLF; WLF accepts full responsibility for the work and the conduct of the study and has access to the data and oversaw the decision to publish.

#### Reference

- Giulianotti PC, Coratti A, Angelini M, Sbrana F, Cecconi S, Balestracci T, Caravaglios G (2003) Robotics in general surgery: personal experience in a large community hospital. Arch Surg 138: 777–784
- Giulianotti PC, Angelini M, Coratti A et al (2002) (2002) Technique de la gastrectomie subtotale robotique. J Coelio-Chirurgie 43:55–60
- Hashizume M (2003) Sugimachi K (2003) robot-assisted gastric surgery. Surg Clin North Am 83:1429–1444
- Song J, Oh SJ, Kang WH, Hyung WJ, Choi SH, Noh SH (2009) Robot-assisted gastrectomy with lymph node dissection for gastric cancer: lessons learned from an initial 100 consecutive procedures. Ann Surg 249:927–932
- Woo Y, Hyung WJ, Pak KH, Inaba K, Obama K, Choi SH, Noh SH (2011) Robotic gastrectomy as an oncologically sound alternative to laparoscopic resections for the treatment of early-stage gastric cancers. Arch Surg 146:1086–1092
- Song J, Kang WH, Oh SJ, Hyung WJ, Choi SH, Noh SH (2009) Role of robotic gastrectomy using da Vinci system compared with laparoscopic gastrectomy: initial experience of 20 consecutive cases. Surg Endosc 23:1204–1211
- Heemskerk J, van Gemert WG, de Vries J, Greve J, Bouvy ND (2007) Learning curve of robot-assisted laparoscopic surgery compared with conventional laparoscopic surgery: an experimental study evaluating skill acquisition of robot-assisted laparoscopic tasks compared with conventional laparoscopic tasks in inexperienced users. Surg Laparosc Endosc Percutan Tech 17:171–174
- Park SS, Kim MC, Park MS, Hyung WJ (2012) Rapid adaptation of robotic gastrectomy for gastric cancer by experienced laparoscopic surgeons. Surg Endosc 26:60–67
- Kim HI, Park MS, Song KJ, Woo Y, Hyung WJ (2014) Rapid and safe learning of robotic gastrectomy for gastric cancer: multidimensional analysis in a comparison with laparoscopic gastrectomy. Eur J Surg Oncol 40:1346–1354
- Huang KH, Lan YT, Fang WL, Chen JH, Lo SS, Li AF, Chiou SH, Wu CW, Shyr YM (2014) Comparison of the operative outcomes and learning curves between laparoscopic and robotic gastrectomy for gastric cancer. PLoS One 9:e111499
- Huscher CG, Mingoli A, Sgarzini G, Sansonetti A, Di Paola M, Recher A, Ponzano C (2005) Laparoscopic versus open subtotal gastrectomy for distal gastric cancer: five year results of a prospective randomized trial. Ann Surg 241:232–237
- Hur H, Jeon HM, Kim W (2008) Laparoscopy-assisted distal gastrectomy with D2 lymphadenectomy for T2b advanced gastric cancers: three years experience. J Surg Oncol 98:515–519
- Lee SW, Nomura E, Bouras G, Tokuhara T, Tsunemi S, Tanigawa N (2012) Long-term oncologic outcomes from laparoscopic gastrectomy for gastric cancer: a single-center experience of 601 consecutive resections. J Am Coll Surg 211:33–40
- Hwang SI, Kim HO, Yoo CH, Shin JH, Son BH (2009) Laparoscopic-assisted distal gastrectomy versus open distal gastrectomy for advanced gastric cancer. Surg Endosc 23:1252–1258

- Lee J, Kim W (2009) Long-term outcomes after laparoscopic assisted gastrectomy for advanced gastric cancer: analysis of consecutive 106 experiences. J Surg Oncol 100:693–698
- Son T, Kwon IG, Hyung WJ (2014) Minimally invasive surgery for gastric cancer treatment: current status and future perspectives. Gut Liver 8:229–236
- Wu CW, Hsiung CA, Lo SS, Hsieh MC, Chen JH, Li AF, Lui WY, Whang-Peng J (2006) Nodal dissection for patients with gastric cancer: a randomised controlled trial. Lancet Oncol 7:309–315
- Jin SH, Kim DY, Kim H, Jeong IH, Kim MW, Cho YK, Han SU (2007) Multidimensional learning curve in laparoscopy-assisted gastrectomy for early gastric cancer. Surg Endosc 21:28–33
- Memon MA, Butler N, Memon B (2010) The issue of lymphadenectomy during laparoscopic gastrectomy for gastric carcinoma. World J Gastrointest Oncol 2:65–67
- D'Annibale A, Pende V, Pernazza G, Monsellato I, Mazzocchi P, Lucandri G, Morpurgo E, Contardo T, Sovernigo G (2011) Full robotic gastrectomy with extended (D2) lymphadenectomy for gastric cancer: surgical technique and preliminary results. J Surg Res 166:113–120
- Kim MC, Heo GU, Jung GJ (2010) Robotic gastrectomy for gastric cancer: surgical techniques and clinical merits. Surg Endosc 24: 610–615
- The Japanese Gastric Cancer Association (2011) Japanese classification of gastric carcinoma: 3rd English edition. Gastric Cancer 14: 101–112
- Kim H, Lee SK, Kim YM, Lee EH, Lim SJ, Kim SH, Yang J, Lim JS, Hyung WJ (2015) Fluorescent iodized emulsion for pre- and intraoperative sentinel lymph node imaging: validation in a preclinical model. Radiology 275:196–204
- Lee J, Kim YM, Woo Y, Obama K, Noh SH, Hyung WJ (2015) Robotic distal subtotal gastrectomy with D2 lymphadenectomy for gastric cancer patients with high body mass index: comparison with conventional laparoscopic distal subtotal gastrectomy with D2 lymphadenectomy. Surg Endosc 29:3251–3260
- 25. Lee HJ, Kim HH, Kim MC, Ryu SY, Kim W, Song KY, Cho GS, Han SU, Hyung WJ, Ryu SW; Korean Laparoscopic Gastrointestinal Surgery Study Group (2009) The impact of a high body mass index on laparoscopy-assisted gastrectomy for gastric cancer. Surg Endosc 23:2473–2479
- Lee JH, Paik YH, Lee JS, Ryu KW, Kim CG, Park SR, Kim YW, Kook MC, Nam BH, Bae JM (2007) Abdominal shape of gastric cancer patients influences short-term surgical outcomes. Ann Surg Oncol 14:1288–1294
- 27. Noshiro H, Shimizu S, Nagai E, Ohuchida K, Tanaka M (2003) Laparoscopy-assisted distal gastrectomy for early gastric cancer:

is it beneficial for patients of heavier weight? Ann Surg 238: 680-685

- Yasuda K, Inomata M, Shiraishi N, Izumi K, Ishikawa K, Kitano S (2004) Laparoscopy assisted distal gastrectomy for early gastric cancer in obese and nonobese patients. Surg Endosc 18:1253–1256
- Kim KH, Kim MC, Jung GJ, Kim HH (2006) The impact of obesity on LADG for early gastric cancer. Gastric Cancer 9:303–307
- Park DJ, Lee HJ, Kim HH, Yang HK, Lee KU, Choe KJ (2005) Predictors of operative morbidity and mortality in gastric cancer surgery. Br J Surg 92:1099–1102
- Huang KH, Lan YT, Fang WL, Chen JH, Lo SS, Hsieh MC, Li AF, Chiou SH, Wu CW (2012) Initial experience of robotic gastrectomy and comparison with open and laparoscopic gastrectomy for gastric cancer. J Gastrointest Surg 16:1303–1310
- Hyun MH, Lee CH, Kim HJ, Tong Y, Park SS (2013) Systematic review and meta-analysis of robotic surgery compared with conventional laparoscopic and open resections for gastric carcinoma. Br J Surg 100:1566–1578
- Xiong B, Ma L, Zhang C (2012) Robotic versus laparoscopic gastrectomy for gastric cancer: a meta-analysis of short outcomes. Surg Oncol 21:274–280
- Patriti A, Ceccarelli G, Bellochi R, Bartoli A, Spaziani A, Di Zitti L, Casciola L (2008) Robot-assisted laparoscopic total and partial gastric resection with D2 lymph node dissection for adenocarcinoma. Surg Endosc 22:2753–2760
- 35. Pugliese R, Maggioni D, Sansonna F, Costanzi A, Ferrari GC, Di Lernia S, Magistro C, De Martini P, Pugliese F (2010) Subtotal gastrectomy with D2 dissection by minimally invasive surgery for distal adenocarcinoma of the stomach: results and 5-year survival. Surg Endosc 24:2594–2602
- Yu PW, Tang B, Zeng DZ, Zhao YL, Shi Y, Hao YX, Qian F (2012) Robotic-assisted radical gastreetomy using da Vinci robotic system: a report of 41 cases. Zhonghua Wei Chang Wai Ke Za Zhi 15:121–124
- Zhou JF, Yan S, Bo T, Hao Y, Zeng DZ, Zhao YL, Qian F, Yu PW (2014) Robotic gastrectomy versus laparoscopic gastrectomy for gastric cancer: comparison of surgical performance and short-term outcomes. Surg Endosc 28:1779–1787
- Kwon IG, Cho I, Guner A, Kim HI, Noh SH, Hyung WJ (2015) Minimally invasive surgery as a treatment option for gastric cancer in the elderly: comparison with open surgery for patients 80 years and older. Surg Endosc 29:2321–2330
- Lo SS, Wu CW, Chen JH, Li AF, Hsieh MC, Shen KH, Lin HJ, Lui WY (2007) Surgical results of early gastric cancer and proposing a treatment strategy. Ann Surg Oncol 14:340–347