

REVIEW

Viral Hepatitis: New Data on Hepatitis C Infection

Erzsébet SZABÓ, Gábor LOTZ, Csilla PÁSKA, András KISS, Zsuzsa SCHAFF

2nd Department of Pathology, Semmelweis University, Budapest, Hungary

Viral hepatitis (VH) is almost as old as human beings, at least as old as known human history. However, the natural history and the epidemiology of the disease has undergone changes during the centuries and even recently we have been facing several new aspects. The estimated global prevalence is around 3-5%, which means that approximately 400 million patients are infected with hepatitis B virus⁴⁹ and that there are 170 million infections with hepatitis C virus.^{62,63} The mortality figures are projected to show a 2- to 3-fold increase over the next two decades as hepatitis C virus-infected patients develop cirrhosis, which makes this the leading indication for liver transplantation.^{4,6} These data point to the importance of VH being a significant public health problem worldwide.⁶⁵ The list of **Keywords:** viral hepatitis, hepatitis C, chronic hepatitis

totropic viruses is well known, including hepatitis A (HAV), B (HBV), C (HCV), D (HDV), E (HEV), G (HGV) and F (HFV). HGV and HFV are excluded from the present review, mainly because they are questionable in relation to the causation of liver disease. Our knowledge of HAV, HBV, HDV and HEV has accumulated over the last decade, so the present discussion is focused on HCV, which is currently generating considerable concern and controversy, and is the leading cause of chronic liver disease worldwide. The main questions to be discussed, are: the characterization of the agents' viral genotypes/subtypes, the viral-cell interaction, the pathogenesis of VH, the extrahepatic manifestations of viral infection and hepatocarcinogenesis. (Pathology Oncology Research Vol 9, No 4, 215–221)

Characteristics of HCV, viral replication

The genetically complex HCV has recently been classified as a Hepacivirus of the Flaviviridae family.^{12,17,27,58} The 9.6 kb single-stranded, positive-sense RNA genome encodes a single polypeptide of about 3,010 amino acids in length, which is processed by proteases into structural (at least three) and nonstructural (NS) (six) proteins (*Figure 1*). The function of NS proteins is not completely understood, but, certain aspects are being discovered. Recently we learned that NS5A probably mediates viral IFN-resistance and possibly regulates viral replication.^{25,26} Based on the high level of sequence variation, HCV is classified into 6 major genotypes (1-6) and several subtypes (for a review

see Bartenschlager and Lohmann⁸), having possible significance in both the route of transmission and the histological activity of viral hepatitis^{24,38,48} (*Table 1*).

HCV attaches to the cell surface mainly via receptors (*Figure 2, Table 2*). However, attachment of HCV has been observed to lymphoid cells and red blood cells also.³⁶ CD81 seems to be a key molecule in the cell surface binding to E2,⁴⁴ a putative HCV receptor which belongs to the so called tetraspanin family. It has been shown, however, that HCV internalization is facilitated via LDL (low density lipoprotein) receptors¹ and the virus enters into the cell via endocytosis. More recently, a broadly expressed lipoprotein binding receptor, the human scavenger receptor class B type I was shown to serve as a receptor for HCV.⁵¹ A recent report describes that HCV particles bind specifically to L-SIGN (CD209L) and DC-SIGN which function as capture receptors for HCV and play an important role in pathogenesis and liver tropism.²²

HCV replicates in the cytoplasm of the hepatocytes. The majority of core protein (p21) is formed and can be located in the endoplasmic reticulum (ER), however, shorter

Received: Oct 6, 2003; accepted: Nov 6, 2003

Correspondence: Zsuzsa SCHAFF MD, PhD, DSc, 2nd Department of Pathology, Semmelweis University, Üllői u. 93, H-1091 Budapest, Hungary. Tel/fax: 36-1-215-6921, E-mail: schaff@korb2.sote.hu

This work has been supported by grants Bio-00014/2001, ETT-077/2003, NKFP-1A/0023/2002 and OTKA T 037838

Table 1. Terminology relating to hepatitis C viral genomic heterogeneity

Terminology	Definition	Nucleotide similarity (%)
Genotype (1-6)	Major genetic group based on similarity of nucleotide sequence	65.7 – 68.9
Subtype (a, b, etc.)	Genetically closely related viruses within of nucleotide sequence	76.9 – 80.1
Quasispecies	Complex of genetic variants within individual isolates	90.8 – 99

portions (p19, p16) of capsid proteins are transported to the nucleus¹⁷ (Figure 2), which might have effect on the genes related to cell proliferation, activating NFkB and STAT. A specific characteristic of the HCV is the high variability of its nucleotid sequence.^{12,21,24,25} The viral RNA-dependent RNA polymerase is mainly responsible for this „inaccuracy”, which leads to formation of quasi-species. The various core proteins are differently expressed in the HCV genotypes influencing, for example, the activation of NFkB.²³ The E2 region is the most variable region of the genome, which explains the „escape” of the viral protein from the neutralizing antibodies.

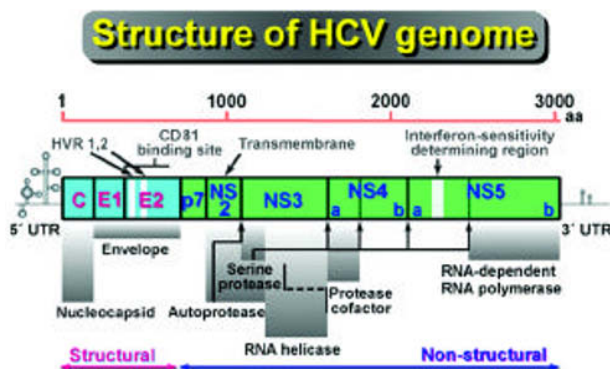

**Figure 1. Structure of HCV genome.**

Several studies have located the different viral proteins in the cytoplasm, mainly in association with or near the endoplasmic reticulum (Figures. 2,3). Based on confocal microscopic studies, it has been demonstrated that the HCV RNA replication involves specific intracellular lipid membranes.⁷

Very recently a new HCV protein, so called „F” protein, has been described.¹³ The F protein received its name because of frameshifting – ribosomes shift from the normal („zero”) reading frame to the –2/+1 reading frame – to generate a 17-kDa protein.¹³ Antibodies to this protein can be detected during natural HCV infection. The F protein was found located at the ER as the core and other proteins, and is presumed to play role in viral morphogenesis and/or replication. The „slipperiness” of the HCV-1 frameshift signal raises the possibility that the F protein might be synthesized through multiple frameshifting events at multiple sites. This would explain the sequence heterogeneity of HCV.

Attachment is followed by entry into the cell; the virus is uncoated, exposing the positive-strand RNA genome (Figures 2). After translation, a single large polyprotein is produced, which is to be cleaved into structural and non-structural proteins. The positive-strand RNA serves as a template for generating a negative-strand RNA, which binding to the NS proteins forms a replicating complex producing further positive-strand RNA (for review see Chang et al¹²).

It is important to learn more about HCV structure and replication because gene therapy might provide a possibility for the treatment of HCV infection. RNA interference which blocks gene expression might provide a new approach, which at present has proved to be effective in tissue culture systems.^{32,64}

The question is what do we see during HCV replication by light (LM) or electron microscopy (EM)? It is well documented that characteristic membrane changes of the endoplasmic reticulum (4 types of alterations) can be observed in chimpanzees infected by HCV,⁵⁴ which can not be seen in human biopsies. In human livers, however, several „virus-like” particles have been described, some measuring 50-60 nm in diameter, consisting of a dense

Table 2. Receptors for HCV

CD81 ⁴⁴	tetraspanin family, high affinity for E ₂ binding, isolate specific expressed in most cell types (required, but not sufficient)
LDL-R ¹	(low density lipoprotein receptor) mediate internalization via binding to virus- LDL particles
hSR-BT ⁵¹	(human scavenger receptor class B type I) CD36 superfamily, E ₂ binding, selective species specific
Others	?

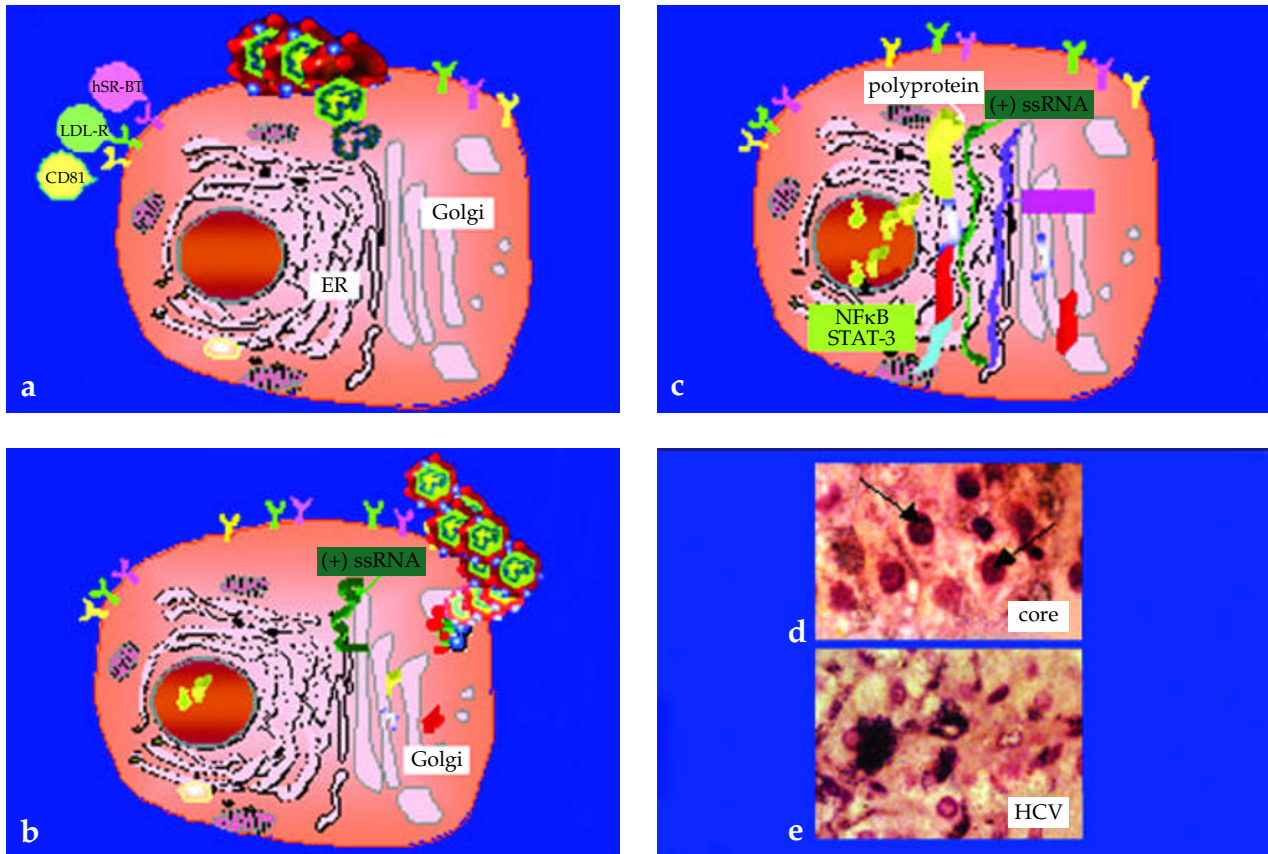

Figure 2. Replication cycle of HCV. (a) The virus attaches to the cell surface via receptors, internalization, uncoating in the cytoplasm. (b) A single polyprotein is formed, then cleaved into structural and nonstructural proteins. Parts of core protein (p16, p19) enter into the nucleus and might activate NF κ B, STAT-3. (-)ssRNA is transcribed from the (+)ss RNA. (c) Viral assembly occurs in the Golgi-cisternae, then secreted. (d,e) Immunogold detection of core (d) and other (e) viral proteins. The core can be localized in the cytoplasm and the nucleus as well (arrows).

core and covered by a lipid envelope.³⁰ A similar observation was published recently, describing particles lying free in the hyaloplasm.¹⁶ Using anti-core antibodies and immunoelectronmicroscopy, positivity was detected at the endoplasmic reticulum membranes, the Golgi-system and the surface of lipid droplets.⁷

Pathogenesis and histopathological aspects of viral hepatitis

Several international consensus meetings have discussed the characteristics and definition of acute and chronic VH,²⁸ reviewed and updated even recently.⁴⁹ The major new knowledge in the pathogenesis of VH has been the recognition of the role of apoptosis⁵³ and very recently the significance of stem cells.²⁰

The presence of apoptotic cells in acute VH, described as Councilman-like bodies, has been known for several decades. The appearance of eosinophilic apoptotic bodies, however, at the „interface“, at the site of piecemeal necro-

sis in chronic hepatitis has been recognized only in the last few years⁵³ (Figures 4).

Several studies have shown increased expression of Fas (CD95) in virus-infected hepatocytes in human and chimpanzee livers⁵³ (Figures 5). Increased TGF β 1 – as another apoptosis inducing factor – in correlation with the activity of chronic hepatitis has been demonstrated as well.⁴⁰

Very recently the role of stem cells in several diseases including VH has come into focus. Through normal proliferation, hepatocytes restore the liver, re-entering the cell cycle from the G₀ phase.²⁰ In mild or moderate parenchymal cell loss it is also thought of as the main response to restoration. However, in more severe damage the CK-7/CK-19 positive, so called „oval cells“ or „ductular type cells“ proliferate and probably differentiate into hepatocytes^{37,41} (Figures 6a,b). A new marker for the stem cells has been published recently,¹⁰ which partially overlaps with the CK-7/CK-19 positivity. Its significance will be known only in the future. The „third defense system“ against cellular loss resides in the bone marrow. This

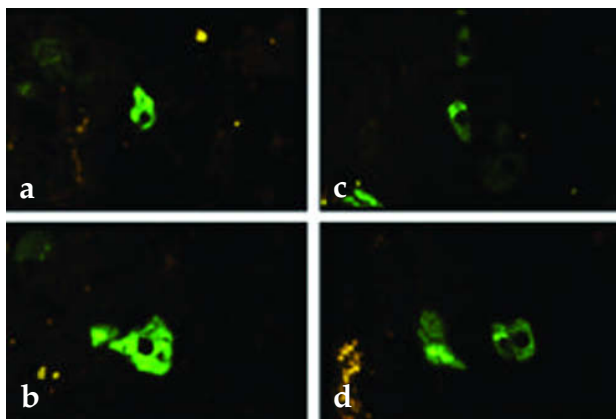

Figure 3. Immunofluorescence localization of HCV on frozen liver. Reaction with an antibody against the whole viral protein (a, b) and the core antigen (c, d).

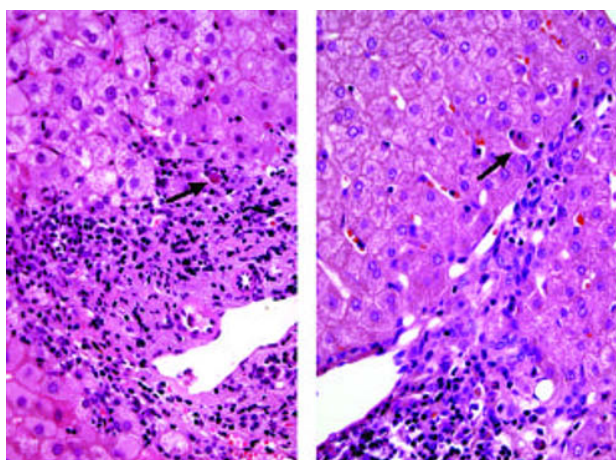

Figure 4. Apoptotic bodies (arrows) at the interface.

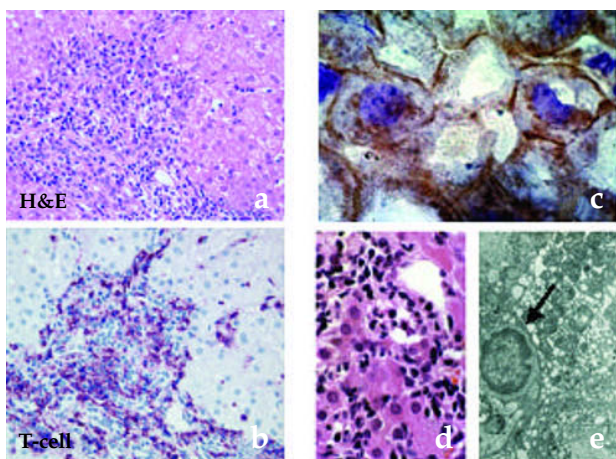

Figure 5. Close association of lymphoid cells and hepatocytes at the interface in CH-C (a,b,d,e). Strong expression of CD95 (FAS) on the hepatocyte membranes after HCV infection (c).

haematopoietic stem cell population probably plays role in more significant regeneration.^{3,34}

Major new knowledge has accumulated in understanding the pathogenesis of fibrosis and about the possibility to reverse the process.^{47,61} Several changes have been recognized in the composition of the extracellular matrix, which might be a target for drug therapy.¹⁸ An example of this is the decrease of decorin expression after IFN treatment.³¹ New data indicate the relationship between genotypes of HCV and the histopathology of CH-C.² It has been demonstrated that HCV genotype 1b has a worse prognosis than other genotypes. The „well accepted” observation, however, that steatosis is significantly greater in association with HCV type 3a^{38,57} might be questionable. Our study including 120 CH-C patients with genotype 1b and found the same percentage of steatosis as in a published series with HCV-3 genotype.⁵⁰ It seems to be proved that CH-C is associated with steatosis more often than CH of other etiology. The cause of this, however, is not clear, the interference of the viral core component with lipid metabolism has been suggested.⁷

The evaluation or scoring of the liver biopsy materials obtained from patients with CH have been revised several times in the last years. After the initial Knodell scoring,³³ the most widely used systems have been proposed by Ishak et al²⁹ and Scheuer et al.⁵⁶ The METAVIR cooperative study group published a similar reliable and useful evaluation system.⁹ Comparison of the different scoring systems proved that the choice should be dictated by the preference of the team; the clinician and the pathologist.^{49,55}

Extrahepatic manifestation of HCV infection

HCV is a hepatotropic virus, however, it has been demonstrated that it might replicate in lymphocytes and in certain macrophages.³⁹ Diseases associated with HCV infection are numerous (Tables 3,4,5). Our group has shown that HCV might attach to the surface of erythrocytes, becoming internalized: a newly recognized „hiding mechanism” for HCV and probably important in the transmission of the infection.³⁶ Several neurological disorders are associated with HCV infection (Table 3). Few studies have shown the presence of HCV-RNA in the central nervous system (CNS) and the peripheral nerve tissue,¹⁵ which might explain the neurological symptoms in CH-C. More recently negative strand HCV-RNA has been demonstrated by in situ hybridization in the glia cells, suggesting that HCV might even replicate in the CNS.¹⁴ Dermatological manifestations of HCV infection have been detected as well^{14,46} (Table 4). In one of our recent studies we detected positive strand HCV-RNA in altered skin lesions, not found at all in the normal areas.⁴⁶

The mechanism of tissue alterations in the extrahepatic manifestation of HCV infection is not completely clear,

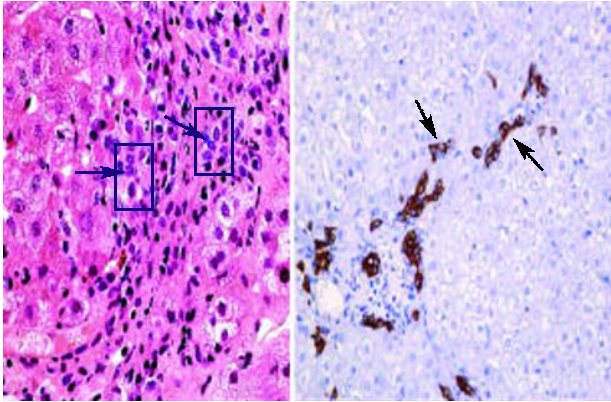

Figure 6. Ductular proliferation in CH-C. Stem cells have „oval” shape (a) and Ck-7 immun-positivity (b).

but several possibilities might exist. The deposition of viral antigen–antibody complexes has been shown in different vascular structures or autoantibody production, both causing vasculitis, glomerulonephritis, autoimmune thyroiditis, etc (for review see Pár et al⁴³). Cryoglobulinemia in HCV patients is well known and the association with B-cell non-Hodgkin lymphomas has been suggested, too.⁴²

HCV and hepatocarcinogenesis

Since the discovery and identification of HCV, data have proved an association between HCV and hepatocellular carcinoma (HCC).^{11,35,59,60} In HBV-associated HCC, the pathomechanism of hepatocarcinogenesis is better understood (although not exactly clear), as this is a DNA virus.³⁵ Based on the pathogenesis of HCV infection, however, the mechanism of HCC formation is more difficult to explain. As it has been shown, HCV is an RNA virus, replicated in the cytoplasm with no reverse transcriptase, so no integration occurs into the cell genome, in contrast to HBV infection.³⁵ HCV does not seem to be a directly cytopathic virus. The viral proteins expressed stimulate the host immune system, through which the death of infected hepatocytes occurs. This explains why activated T cells predominate in the inflammatory infiltrate and T and B lymphocytes and different antigen presenting reticulum cells are present in the portal tract, occasionally forming even lymphoid follicles. Besides, HLA I is expressed highly in hepatocytes, HLA I and II in T lymphocytes and HLA II in endothelial cells.⁵³

The repeated necroinflammatory effects and cell death lead to hepatocyte proliferation, with acceleration of the cell cycle, as well as progressive accumulation of mutations and genomic instability.⁴⁵ Allelic imbalance has been shown to occur frequently in hepatitis-related HCC.¹⁹

A recent study⁵ using cDNA microarray analysis has demonstrated that a total of 53 genes are consistently dys-

regulated in macroregenerative and dysplastic nodules in end-stage HCV-induced cirrhosis. The list of gene expression alters, including transcription factors and house-keeping genes, several growth factors and cytokines. Several previous studies showed the upregulation and increased expression of TGF α , IGF and changes in their receptors.⁵²

HCV does not integrate into the genome of the hepatocytes. Several viral proteins, however, have been suggested to be associated with hepatocarcinogenesis, especially the core and NS5.^{35,58} The data presently discussed suggest that besides HBV, HCV is also able to drive the hepatocytes in an accelerated cycle through increased virus induced apoptosis and proliferation. Depending on the host immune response and several viral factors, elimination of the infection or chronic

Table 3. Association of HCV and central nervous system

- Fatigue
- Progressive encephalomyelitis
- Chronic sensory neuropathy
- Guillain-Barré syndrome
- Peripheral neuropathy
- Quality of life measurement
- Others

Table 4. Dermatological manifestation associated with HCV¹⁴

- Vasculitis
- Pruritus
- Porphyria cutanea tarda
- Urticaria
- Erythema nodosum
- Granuloma annulare
- Lichen ruber planus
- Others

Table 5. Extrahepatic manifestation of HCV infection

- Haematopoietic system
 - Lymphocytes, macrophages/monocytes
 - Aplastic anaemia
 - Autoimmune thrombocytopenia
 - B-cell lymphoma
- Association with erythrocytes
- Glomerulonephritis
- Skin alterations
- Arthritis, myalgia
- Endocrine system
- Central nervous system
- Others

inflammation may develop varying in intensity and propensity. Viral proteins such as HBx and HCV core protein may directly interfere with gene products responsible for cell proliferation and growth. The genomic integration of HBV-DNA may increase the genomic instability which favors the development of clones bearing genetic defects. The increased growth stimulus may help the clonal expansion of the damaged cells, finally leading to hepatocellular carcinoma.

HBV and HCV might therefore result in the development of hepatocellular carcinoma directly, interfering with the genome and different gene products, and in part indirectly, by means of increased cell proliferation – through chronic hepatitis and cirrhosis.

References

1. Agnello V, Abel G, Elfahal M, et al: Hepatitis C virus and other flaviviridae viruses enter cells via low density lipoprotein receptor. *Proc Natl Acad Sci USA* 96: 12766-12771, 1999
2. Adinolfi LE, Utili R, Andreana A, et al: Relationship between genotypes of hepatitis C virus and histopathological manifestations in chronic hepatitis C patients. *Eur J Gastroenterol Hepatol* 12: 299-304, 2000
3. Alison MR, Poulson R, Jeffery R, et al: Hepatocytes from non-hepatic adult stem cells. *Nature* 406: 257, 2000
4. Alter MJ, Kruszon-Moran D, Nainon OV, et al: The prevalence of hepatitis C virus infection in United States, 1988 through 1994. *N Engl J Med* 321: 556-562, 1999
5. Ander RA, Yerian LM, Tretiakova M, et al: cDNA microarray analysis of macroregenerative and dysplastic nodules in end-stage hepatitis C virus-induced cirrhosis. *Am J Pathol* 162: 991-1000, 2003
6. Armstrong GL, Alter MJ, McQuillan GM, et al: The past incidence of hepatitis C virus infection: implications for the future burden of chronic liver disease in the United States. *Hepatology* 31: 777-782, 2000
7. Barba G, Harper F, Harada T, et al: Hepatitis C virus core protein shows a cytoplasmic localization and associates to cellular lipid storage droplets. *Proc Natl Acad Sci USA* 94:1200-1205, 1997
8. Bartenschlager R, Lohmann V: Replication of hepatitis C virus. *J Gen Virol* 81: 1631-1648, 2000
9. Bedossa P, Poynard T: The METAVIR cooperative study group. An algorithm for the grading of activity in chronic hepatitis C. *Hepatology* 24: 289-293, 1996
10. Bisgaard HC, Holmskov U, Santoni-Rugiu E, et al: Heterogeneity of ductular reactions in adult rat and human liver revealed by novel expression of deleted in malignant brain tumor 1. *Am J Pathol* 161: 1187-1198, 2002
11. Buendia MA: Genetics of hepatocellular carcinoma. *Semin Cancer Biol* 10: 185-200, 2000
12. Chang M, Williams O, Mittler J, Qiuantilla A, Carithers RL, Perkins J, Corey L, Gretch DR: Dynamics of hepatitis C virus replication in human liver. *Am J Pathol* 163: 433-444, 2003
13. Choi J, Xu Z, Ou J-H: Triple decoding of hepatitis C virus RNA by programmed translational frameshifting. *Mol Cell Biol* 23: 1489-1497, 2003
14. Crowson AN, Nuovo G, Ferri C, et al: The dermatopathologic manifestations of hepatitis C infection: A clinical, histological, and molecular assessment of 35 cases. *Hum Pathol* 34: 573-579, 2003
15. De Martino L, Sampaolo S, Tucci C, et al: Viral RNA in nerve tissues of patients with hepatitis C infection and peripheral neuropathy. *Muscle and Nerve* 27: 102-104, 2003
16. De Vos R, Verslype C, Depla E, et al: Ultrastructural visualization of hepatitis C virus components in human and primate liver biopsies. *J Hepatol* 37: 370-379, 2002
17. Di Bisceglie AM: Hepatitis C – Virology and future antiviral targets. *Am J Med* 107: 45S-48S, 1999
18. Dudás J, Kovalszky I, Gallai M, et al: Expression of decorin, transforming growth factor beta 1, tissue inhibitor metalloproteinase 1, 2 and type IV collagenases in chronic hepatitis. *Am J Clin Path* 115: 725-735, 2001
19. Edamoto Y, Hara A, Biernat W, et al: Alterations of RB1, p53 and Wnt pathways in hepatocellular carcinomas associated with hepatitis C, hepatitis B and alcoholic liver cirrhosis. *Int J Cancer* 106: 334-341, 2003
20. Forbes S, Vig P, Poulson R, et al: Hepatic stem cells. *J Pathol* 197: 510-518, 2002
21. Gao G, Buskel Z, Seef L, et al: Drift in the hypervariable region of the hepatitis C virus during 27 years in two patients. *J Med Virol* 68: 60-67, 2002
22. Gardner JP, Durso RJ, Arrigale RR, et al: L-sign (CD 209L) is a liver-specific capture receptor for hepatitis C virus. *Proc Natl Acad Sci USA* 100: 4498-4503, 2003
23. Gasztonyi B, Pár A, Kiss K, et al: Activation of the nuclear factor kappa B – key role in oncogenesis? Chronic hepatitis C virus infection and lymphomagenesis. *Orv Hetil* 144: 863-868, 2003
24. Gervain J, Simon G, Papp I, et al: Analysing the type and subtype of hepatitis virus C of chronic viral hepatitis patients in Hungary. *Orv Hetil* 142: 1315-1319, 2001
25. Gervain J, Czibula Á, Simon J, et al: Structure analysis of the PKR-binding region of HCV 1b samples from patients with chronic hepatitis C and the correlation with IFN-sensitivity. *Orv Hetil* 144: 1179-1184, 2003
26. He Y, Katze MG: To interfere and to anti-interfere: The interplay between hepatitis C virus and interferon. *Viral Immunol* 15: 95-119, 2002
27. Houghton M: Hepatitis C viruses. In: Fields Virology, ed 3. (Eds: Fields BN, Knipe DM, Howley PM), Lippincott-Raven, Philadelphia, 1996, pp. 1035-1068
28. International Hepatology Informatics Group: Diseases of the Liver and Biliary Tract. Standardization of Nomenclature, Diagnostic Criteria, and Prognosis. Raven Press, New York, 1994.
29. Ishak K, Baptista A, Bianchi L, et al: Histological grading and staging of chronic hepatitis. *J Hepatol* 22: 696-699, 1995
30. Iwarson S, Schaff Zs, Seto BJ, et al: Retrovirus-like particles in hepatocytes of patients with transfusion-acquired non-A, non-B hepatitis. *J Med Virol* 16: 37-45, 1985
31. Jármy K, Gallai M, Karácsony G, et al: Decorin and actin expression and distribution in chronic hepatitis C following interferon-alfa-2b treatment. *J Hepatol* 32: 993-1002, 2000
32. Kapadia SB, Brideau-Andersen A, Chisari FV: Interference of hepatitis C virus RNA replication by short interfering RNAs. *Proc Natl Acad Sci USA* 100: 2014-2018, 2003
33. Knodell RG, Ishak KG, Black WC, et al: Formulation and application of a numerical scoring system for assessing histological activity in asymptomatic chronic active hepatitis. *Hepatology* 1: 431-435, 1981
34. Korbiling M, Katz RL, Khanna A, et al: Hepatocytes and epithelial cells of donor origin in recipients of peripheral-blood stem cells. *N Engl J Med* 346: 738-746, 2002
35. Lotz G, Kiss A, Kaposi Novák P, et al: Hepatitis viruses and hepatocarcinogenesis. *J Physiol-Paris* 95: 417-422, 2001

36. Lotz G, Simon Zs, Szalay F, *et al*: Localization of hepatitis C virus RNA on human red blood cells by RT-in situ PCR technique. *Scand J Gastroenterol* 37: 578-584, 2002
37. Lowes KN, Brennan BA, Yeoh GC, *et al*: Oval cell numbers in human chronic liver diseases are directly related to disease severity. *Am J Pathol* 154: 537-541, 1999.
38. Mihm S, Fayyazi A, Hartmann H, *et al*: Analysis of histopathological manifestations of chronic hepatitis C virus infection with respect to virus genotype. *Hepatology* 25: 735-739, 1997.
39. Müller HM, Pfaff E, Goeser T, *et al*: Peripheral blood leucocytes serve as a possible extrahepatic site for hepatitis C virus replication. *J Gen Virol* 74: 669-676, 1993.
40. Nagy P, Schaff Zs, Lapis K: Immunohistochemical detection of transforming growth factor- β_1 in fibrotic liver diseases. *Hepatology* 14: 269-273, 1991
41. Paku S, Schnur J, Nagy P, *et al*: Origin and structural evolution of the early proliferating oval cells in rat liver. *Am J Pathol* 158: 1313-1323, 2001
42. Pár A: Hepatitis C virus (HCV) infection – after 12 years. *Advances in the management of chronic hepatitis C*. *Orv Hetil* 143: 2667-2674, 2002
43. Pár A, Telegdy L, Dalmi L, *et al*: Therapy for chronic hepatitis C. *J Physiol* 95: 399-405, 2001
44. Pileri P, Uematsu Y, Campagnoli S, *et al*: Binding of hepatitis C virus to CD81. *Science* 282: 938-941, 1998
45. Pina Dore M, Realdi G, Mura D, *et al*: Genomic instability in chronic viral hepatitis and hepatocellular carcinoma. *Hum Pathol* 32: 698-703, 2001
46. Podányi B: Extrahepatic manifestations and skin diseases associated with hepatitis C virus infection. *Orvosképzés* 1: 1-48, 2003
47. Poynard T, Bedossa P, Opolon P: Natural history of liver fibrosis progression in patients with chronic hepatitis C. *Lancet* 349: 825-832, 1997
48. Ramalho F, Costa A, Pires A, *et al*: Correlation of genotypes and route of transmission with histologic activity and disease stage in chronic hepatitis C. *Digest Dis Sci* 45: 182-187, 2000
49. Rozario R, Ramakrishna B: Histopathological study of chronic hepatitis B and C: a comparison of two scoring systems. *J Hepatol* 38: 223-229, 2003
50. Rubbia-Brandt L, Leandro G, Spahr L, *et al*: Liver steatosis in chronic hepatitis C: a morphological sign suggesting infection with HCV genotype 3. *Histopathology* 39: 119-124, 2001
51. Scarselli E, Ansuini H, Cerino R, *et al*: The human scavenger receptor class B type I is a novel candidate receptor for the hepatitis C virus. *EMBO J* 21: 5017-5025, 2002
52. Schaff Zs, Hsia CC, Sarosi I, *et al*: Overexpression of transforming growth factor- α in hepatocellular carcinoma and focal nodular hyperplasia from European patients. *Hum Pathol* 25: 644-651, 1994
53. Schaff Zs, Lotz G, Eder G, *et al*: Pathomorphology and apoptosis in viral hepatitis. In: *Therapies for Viral Hepatitis*. (Eds: Schinazi RF, Sommadossi JP, Thomas H), Int. Med. Press Ltd, London, 1998, pp. 77-86
54. Schaff Zs, Tabor E, Jackson DR, *et al*: Ultrastructural alterations in serial liver biopsy specimens from chimpanzees experimentally infected with a human non-A, non-B hepatitis agent. *Virchows Arch B* 45: 301-312, 1984
55. Scheuer PJ: Assessment of liver biopsies in chronic hepatitis: how is it best done? *J Hepatol* 38: 240-242, 2003
56. Scheuer PJ, Davies SE, Dhillon AP: Histopathological aspects of viral hepatitis. *J Viral Hep* 3: 277-283, 1996
57. Serfaty L, Andreani T, Giral P, *et al*: Hepatitis C virus induced hypobetalipoproteinemia: a possible mechanism for steatosis in chronic hepatitis C. *J Hepatol* 34: 428-434, 2001
58. Shimotohno K: Hepatitis C virus and its pathogenesis. *Semin Cancer Biol* 10: 233-240, 2000
59. Smith MW, Yue ZN, Geiss GK, *et al*: Identification of novel tumor markers in hepatitis C virus-associated hepatocellular carcinoma. *Cancer Res* 63: 859-864, 2003
60. Tabor E: Hepatocellular carcinoma: global epidemiology. *Digest Liver Dis* 33: 115-117, 2001
61. Wanless IR, Nakashima E, Sherman M: Regression of human cirrhosis. *Arch Pathol Lab Med* 124: 1599-1607, 2000
62. Wasley A, Alter MJ: Epidemiology of hepatitis C: geographic differences and temporal trends. *Semin Liver Dis* 20: 1-16, 2000
63. WHO Global surveillance and control of hepatitis C. Report of a WHO consultation organized in collaboration with the Viral Hepatitis Prevention Board, Antwerp, Belgium. *J Viral Hepatol* 6: 35-47, 1999
64. Wilson JA, Jayasena S, Khvorova A *et al*: RNA interference blocks gene expression and RNA synthesis from hepatitis C replicons propagated in human liver cells. *Proc Natl Acad Sci* 100: 2783-2788, 2003
65. Yen T, Keeffe E, Ahmed A: The epidemiology of hepatitis C virus infection. *J Clin Gastroenterol* 36: 47-53, 2003.